

I Cambiamenti della Chirurgia Urologica Passato, Presente e Futuro

Prof. Pierfrancesco Bassi
Clinica Urologica
Fondazione Policlinico Universitario Gemelli
Università Cattolica del Sacro Cuore

Direzioni 'evolutive'

Conservazione della funzione

Mininvasività

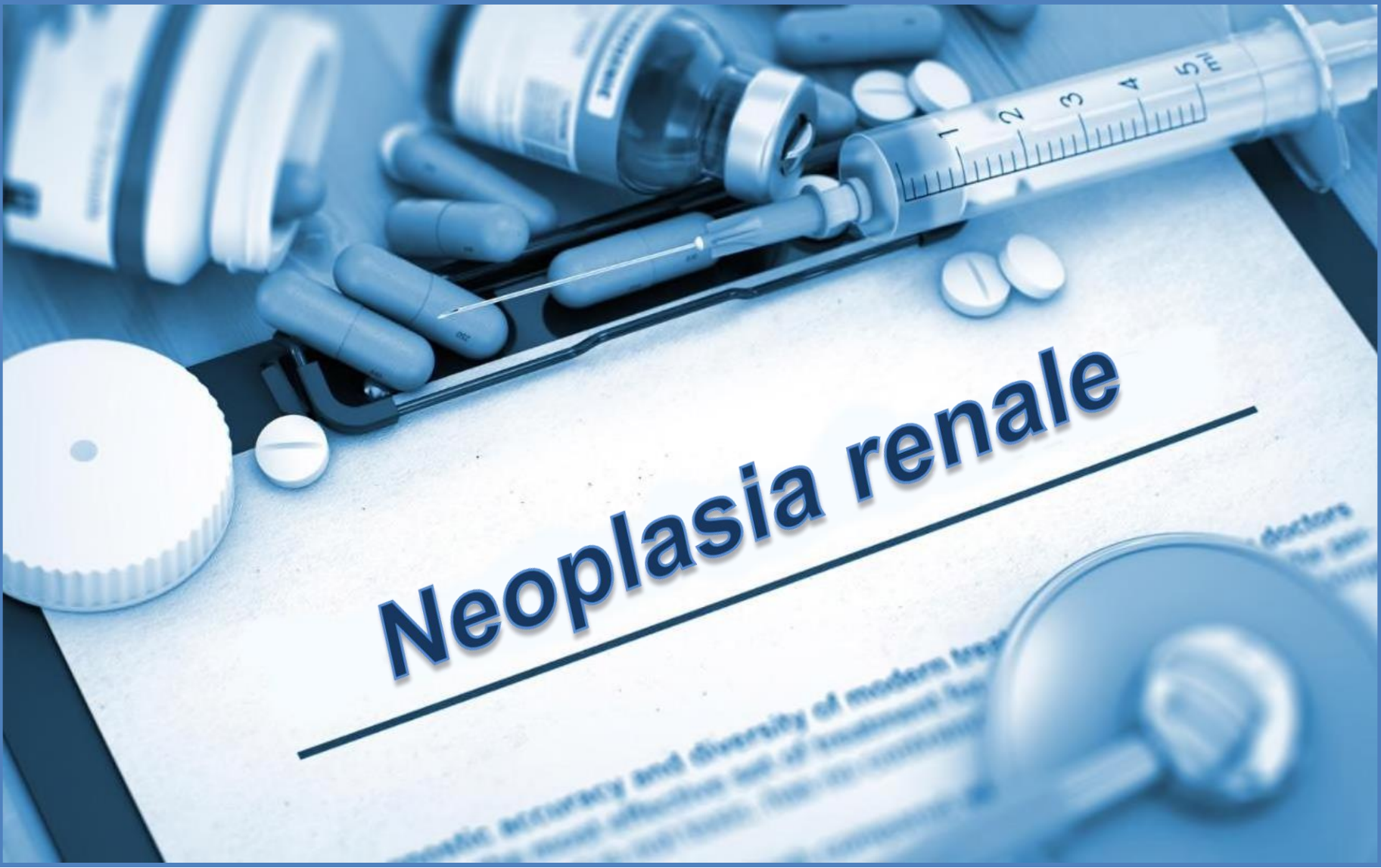

Neoplasia renale

Nefrectomia radicale



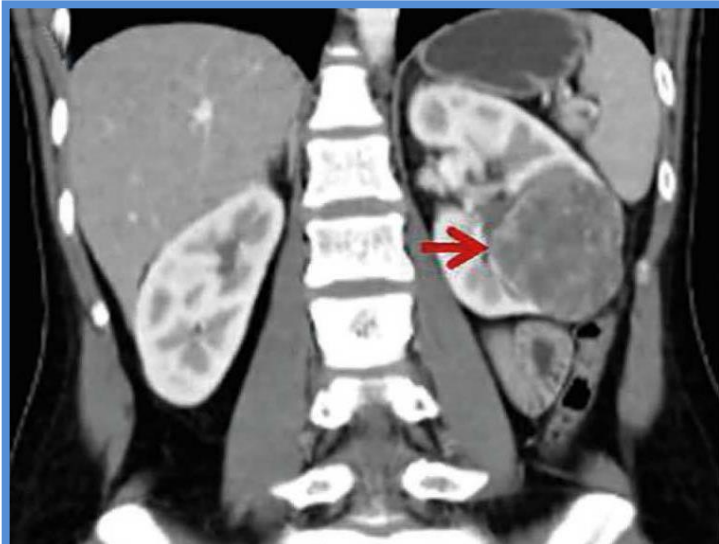

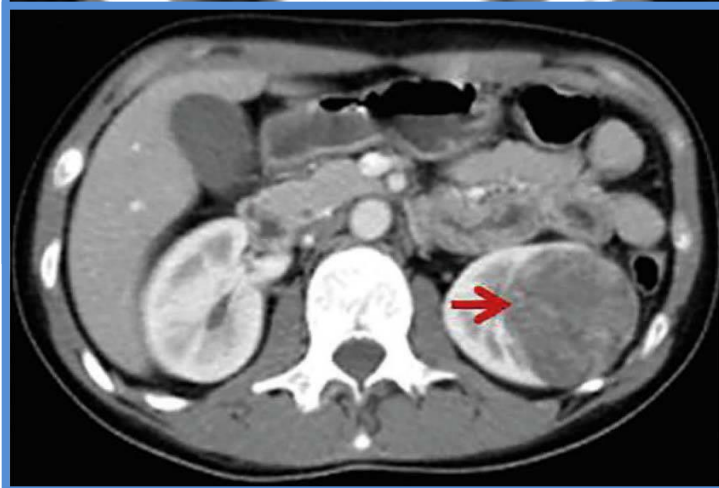

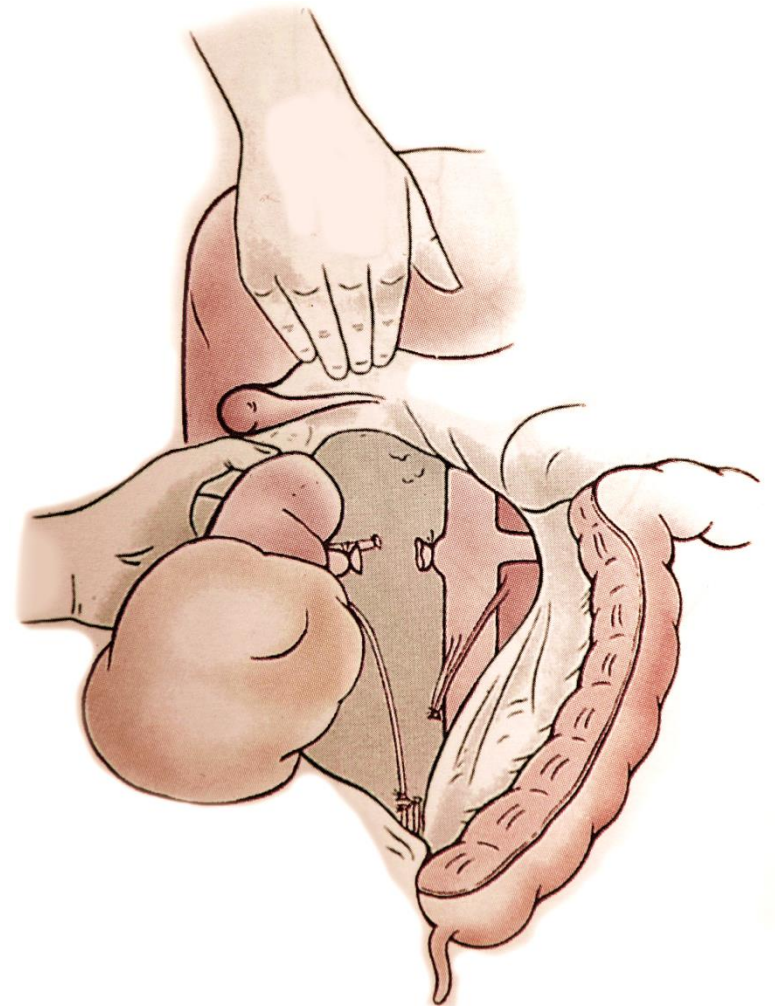

Nefrectomia parziale



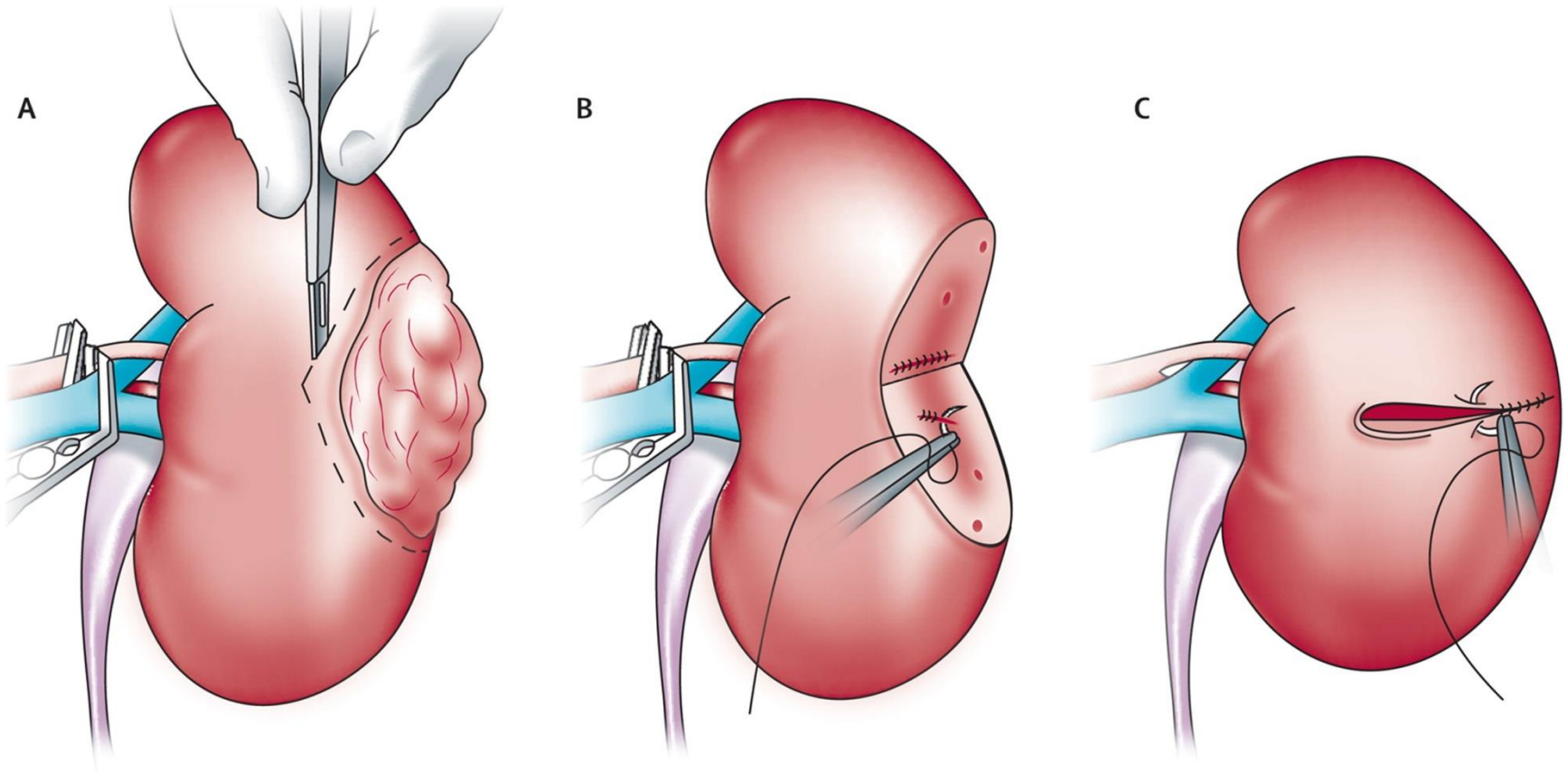

Nephrectomia parziale

Tecnica

Enucleoresection

Minimal margin
enucleoresection

Enucleation

Arterial
clamping

Selecting
clamping

Clamp-less

Nefrectomia parziale

Approccio

Open

Laparoscopica

Robotica

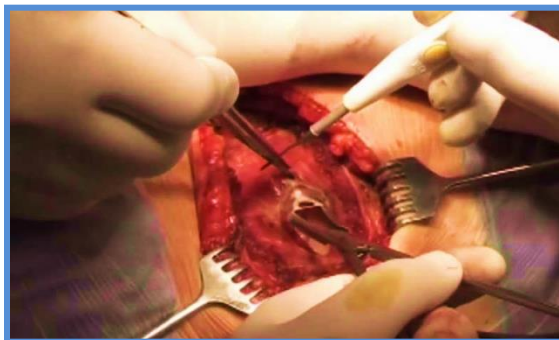

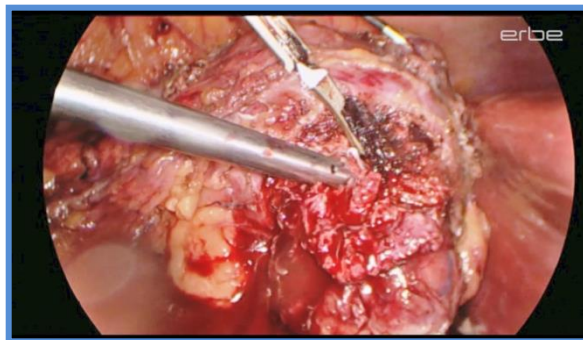

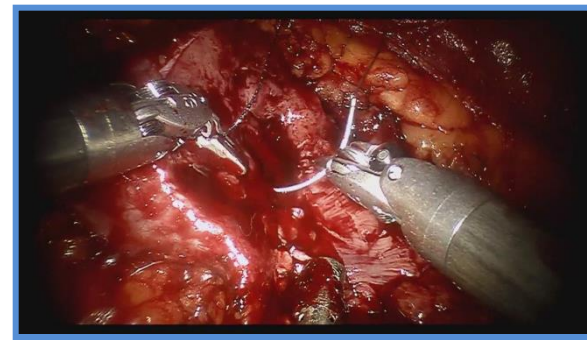

Robot Da Vinci



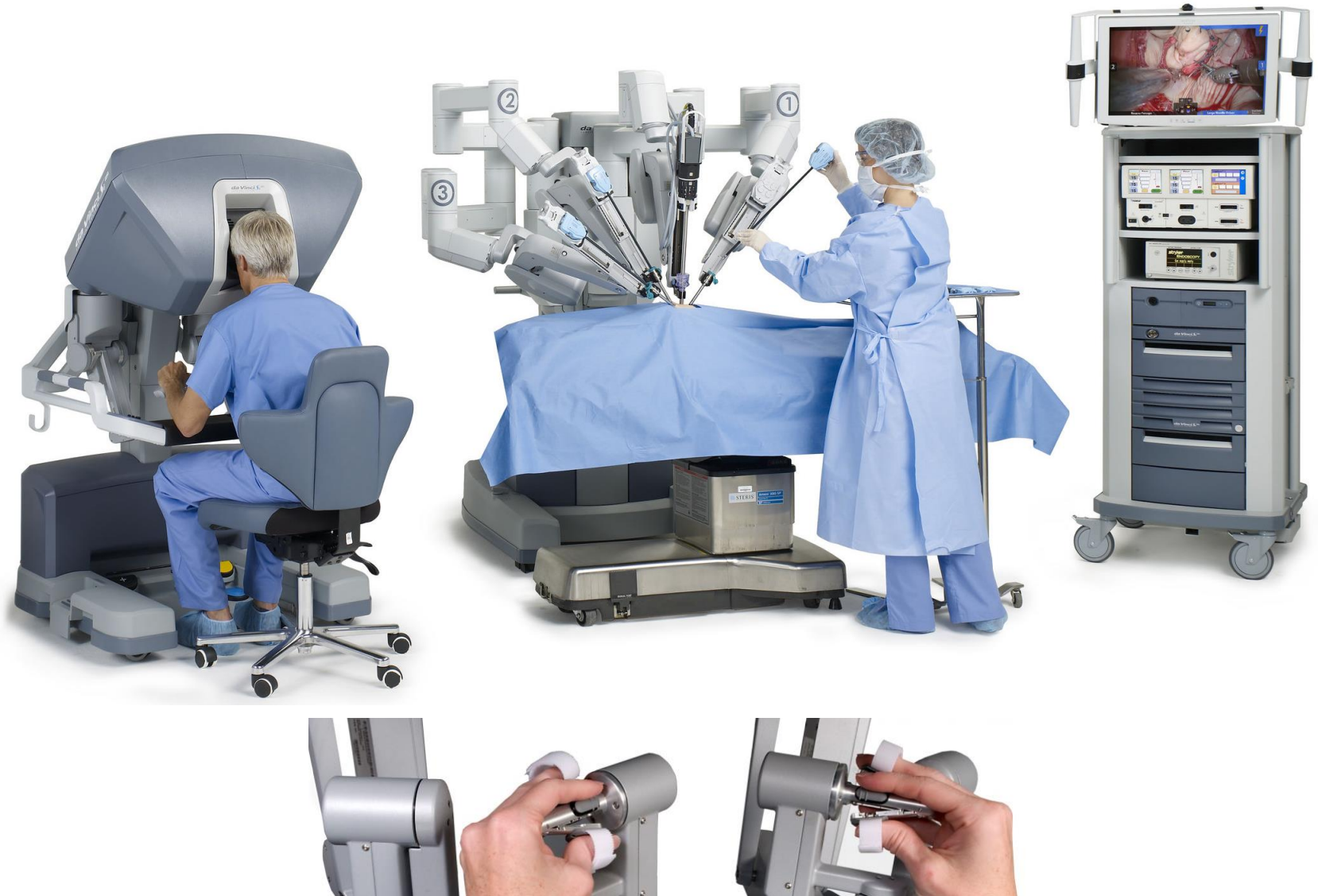

Nefrectomia parziale robotica





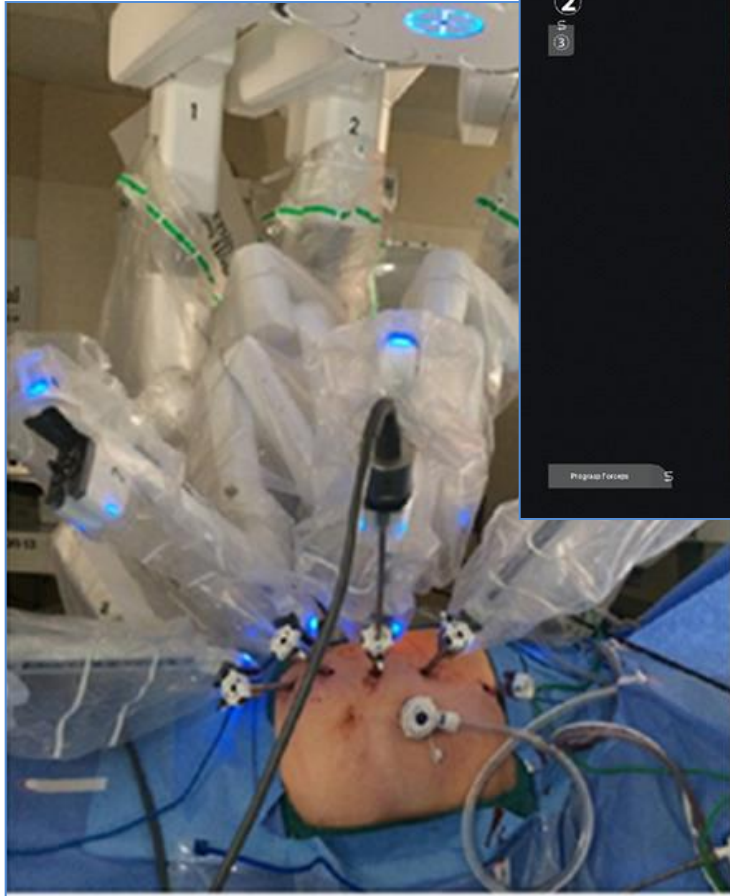

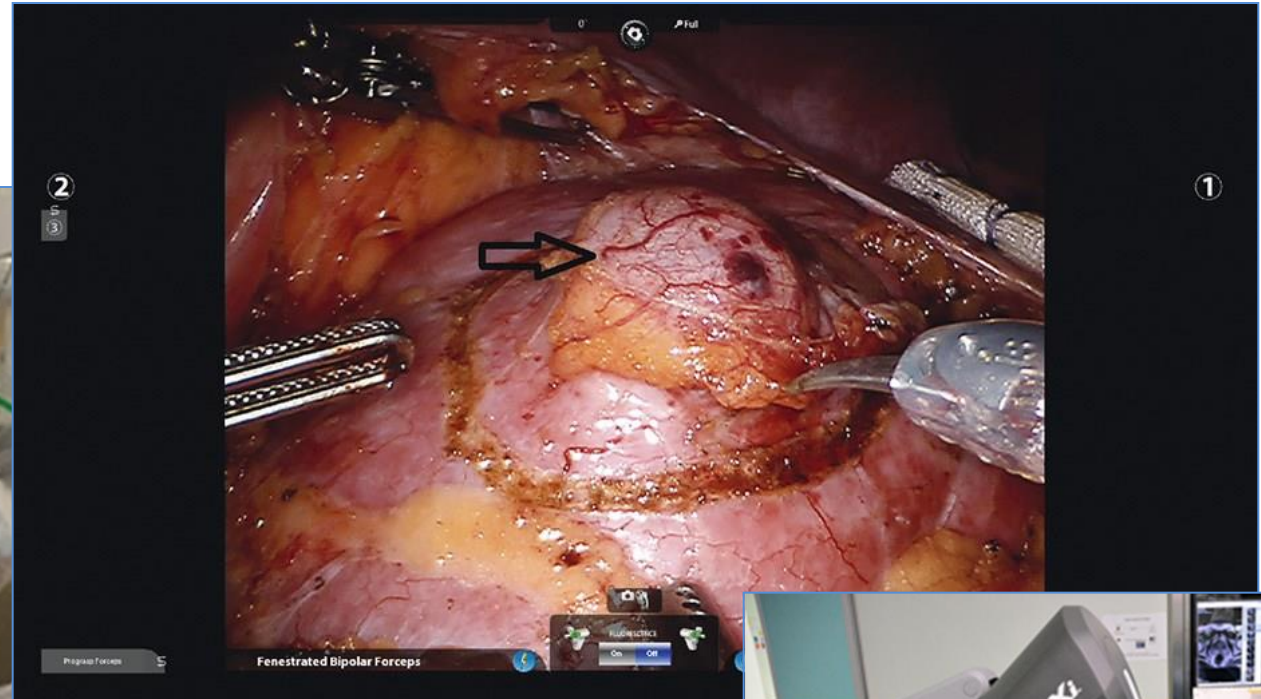

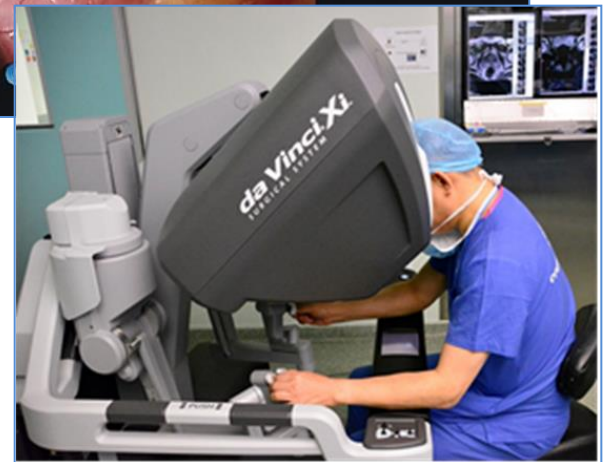

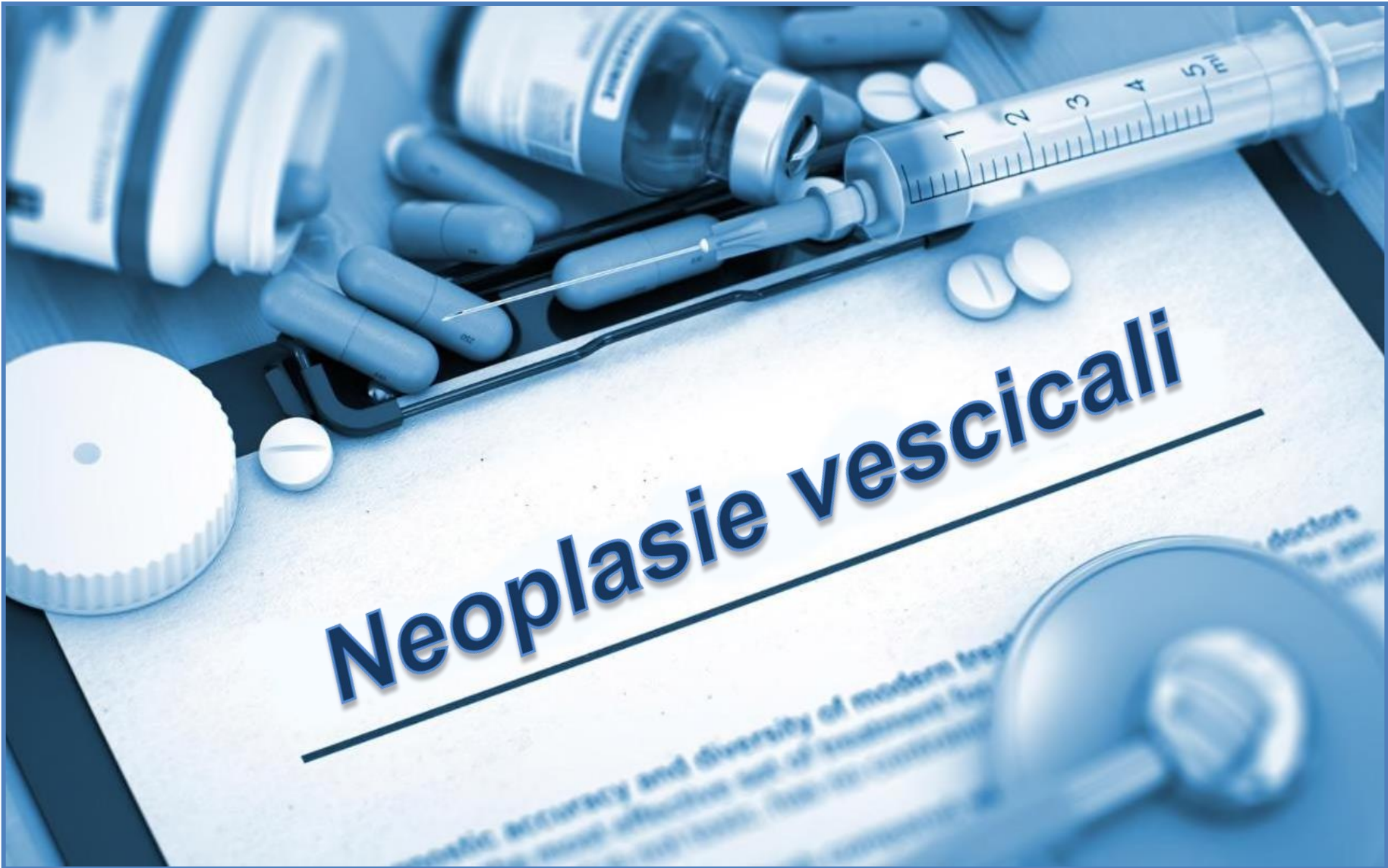

Neoplasie vescicali

Cistectomia radicale

Cistectomia
totale

Cistectomia
anatomica

Approcci
mininvasivi

Derivazioni urinarie

Derivazione esterna non continente



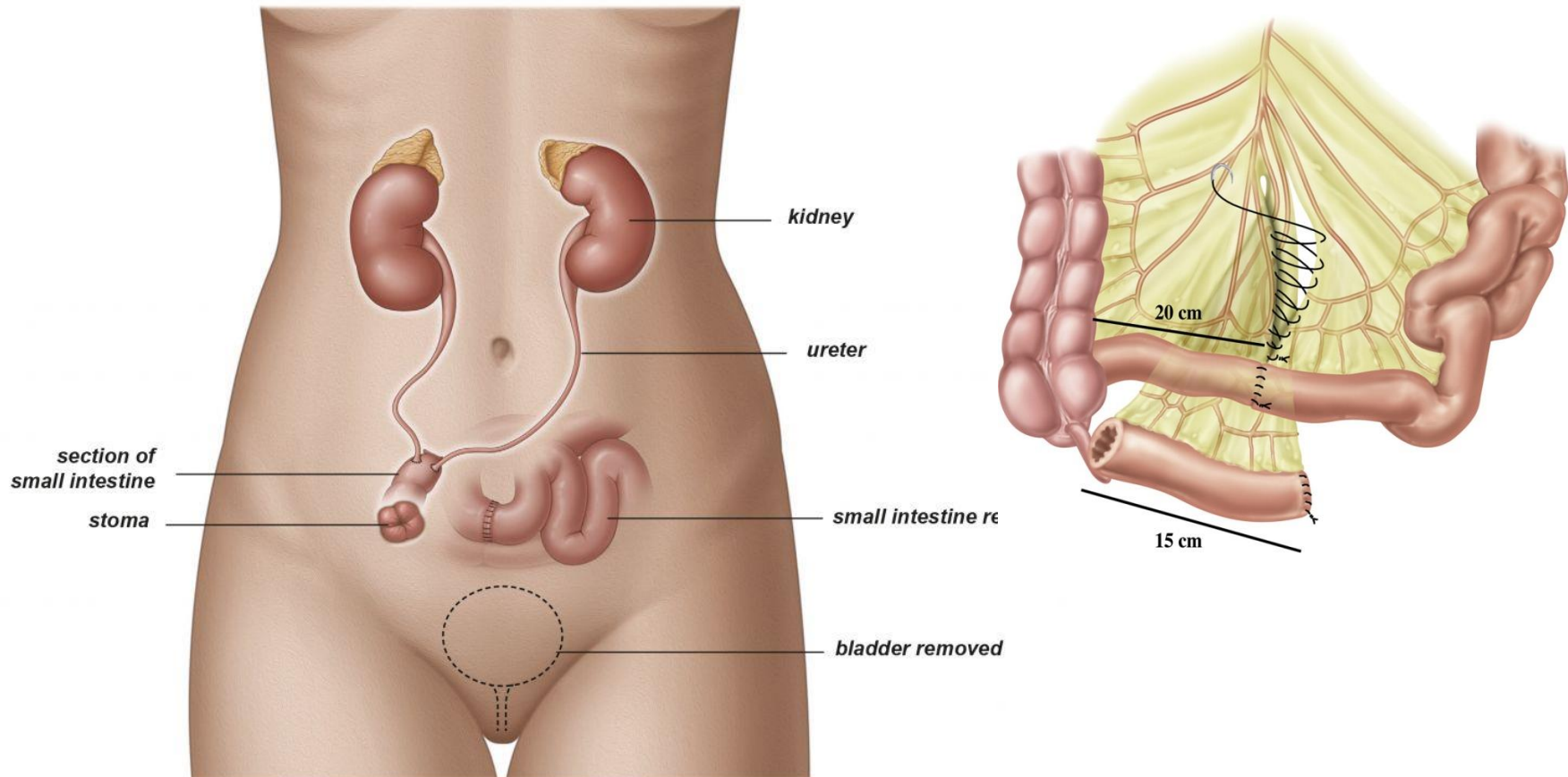

Derivazioni urinarie

Derivazione esterna cateterizzabile



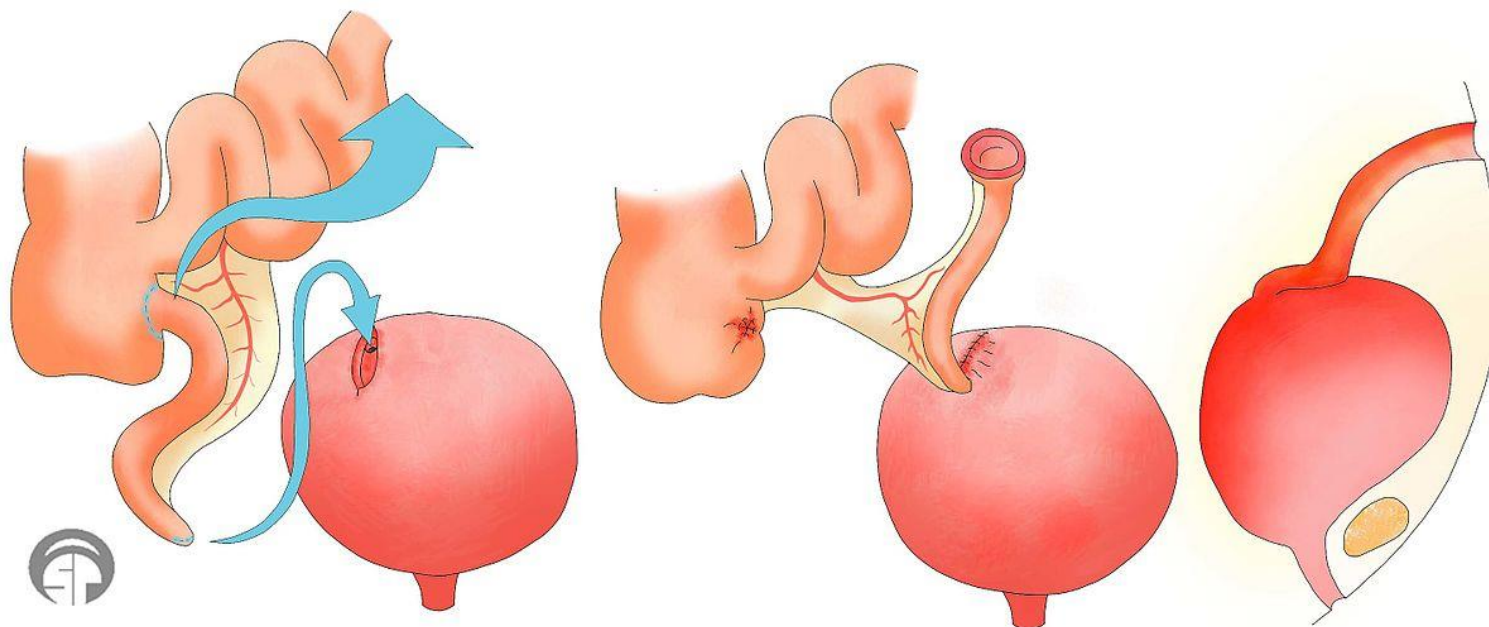

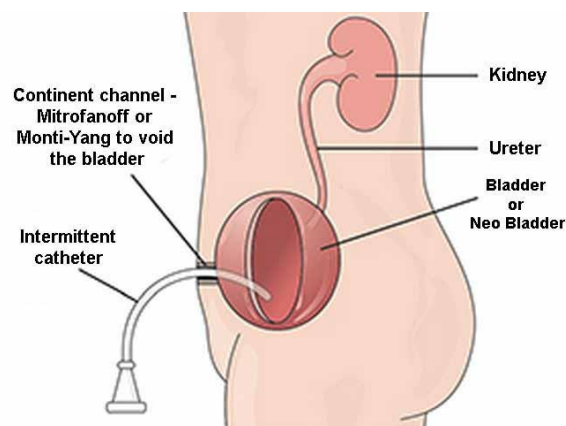

Derivazioni urinarie

Neovesciche ortotopiche



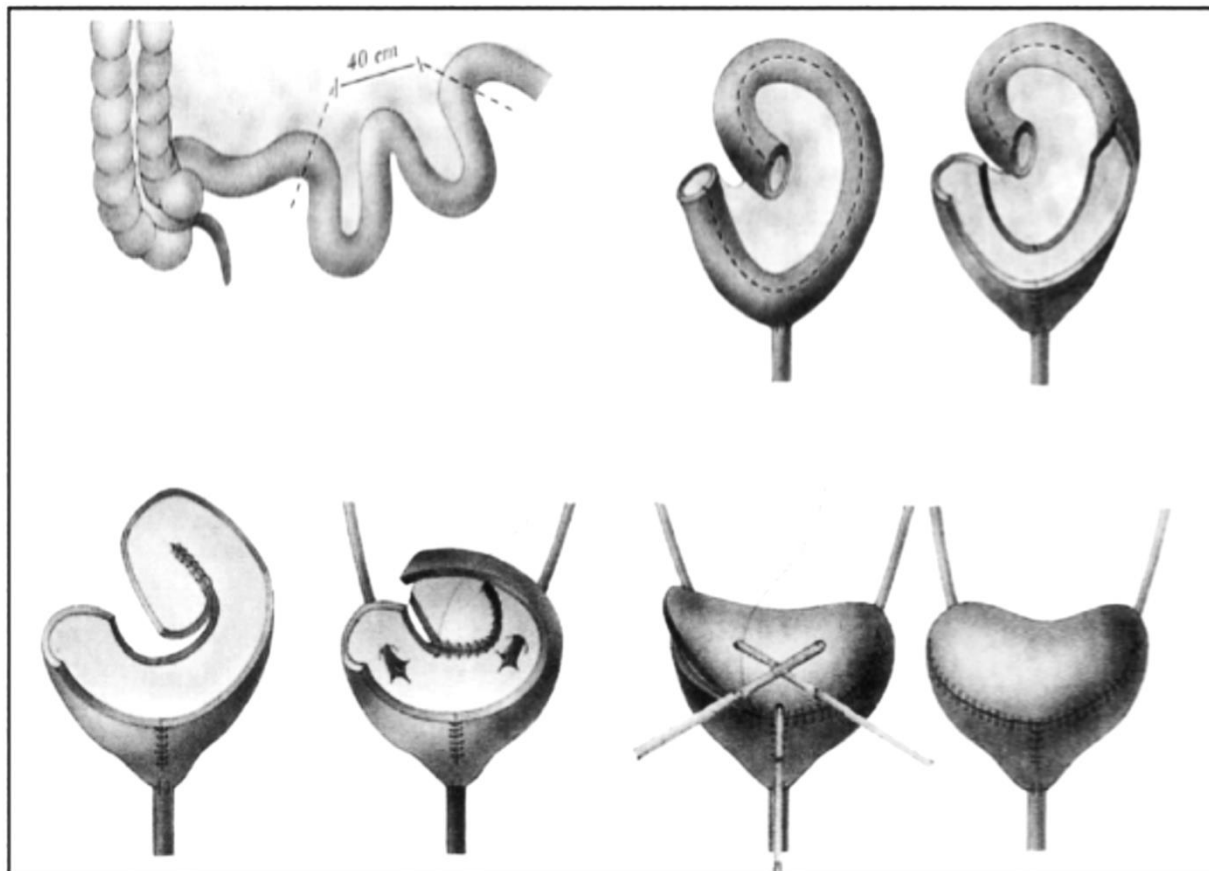

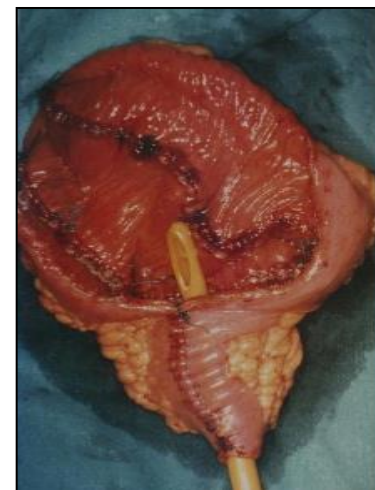

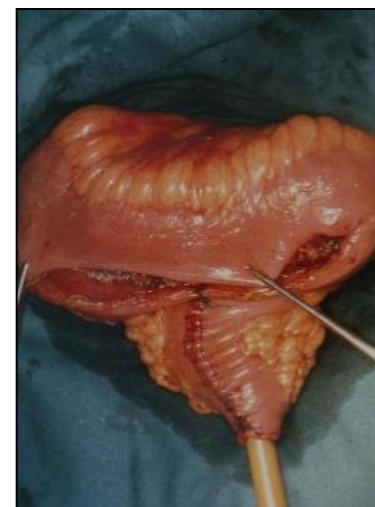

Derivazioni urinarie

Approccio robotico



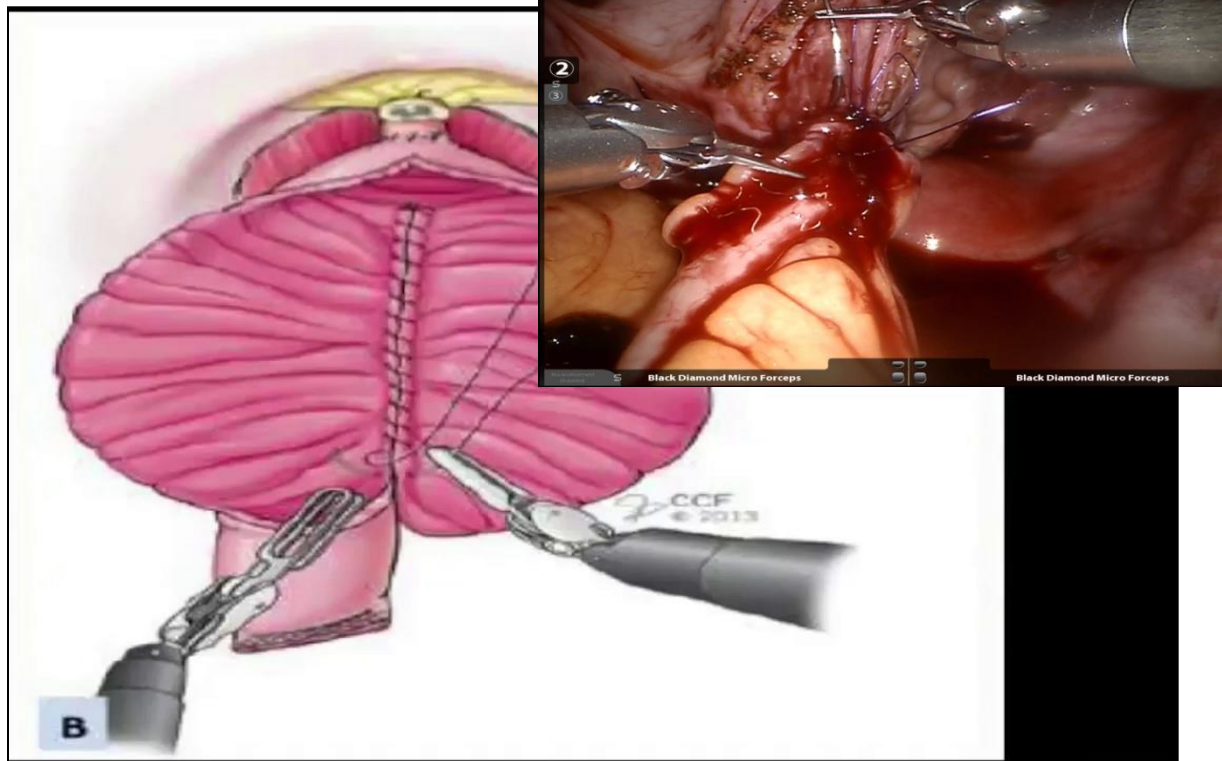

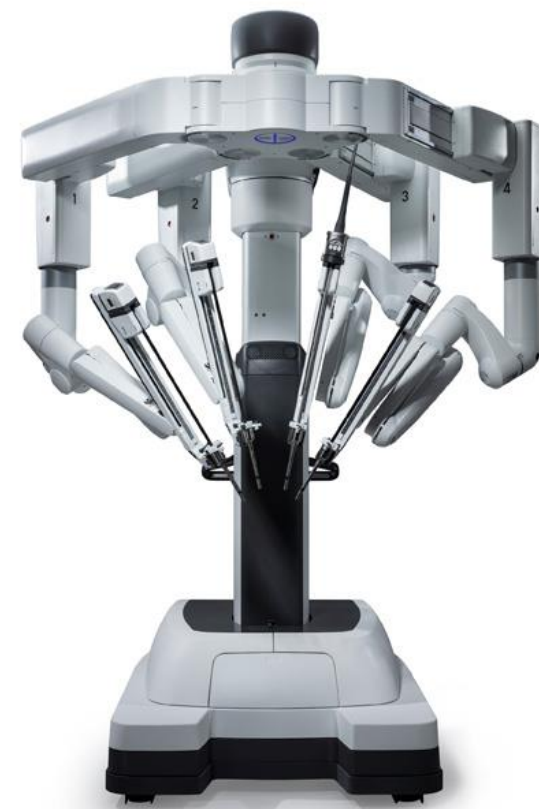

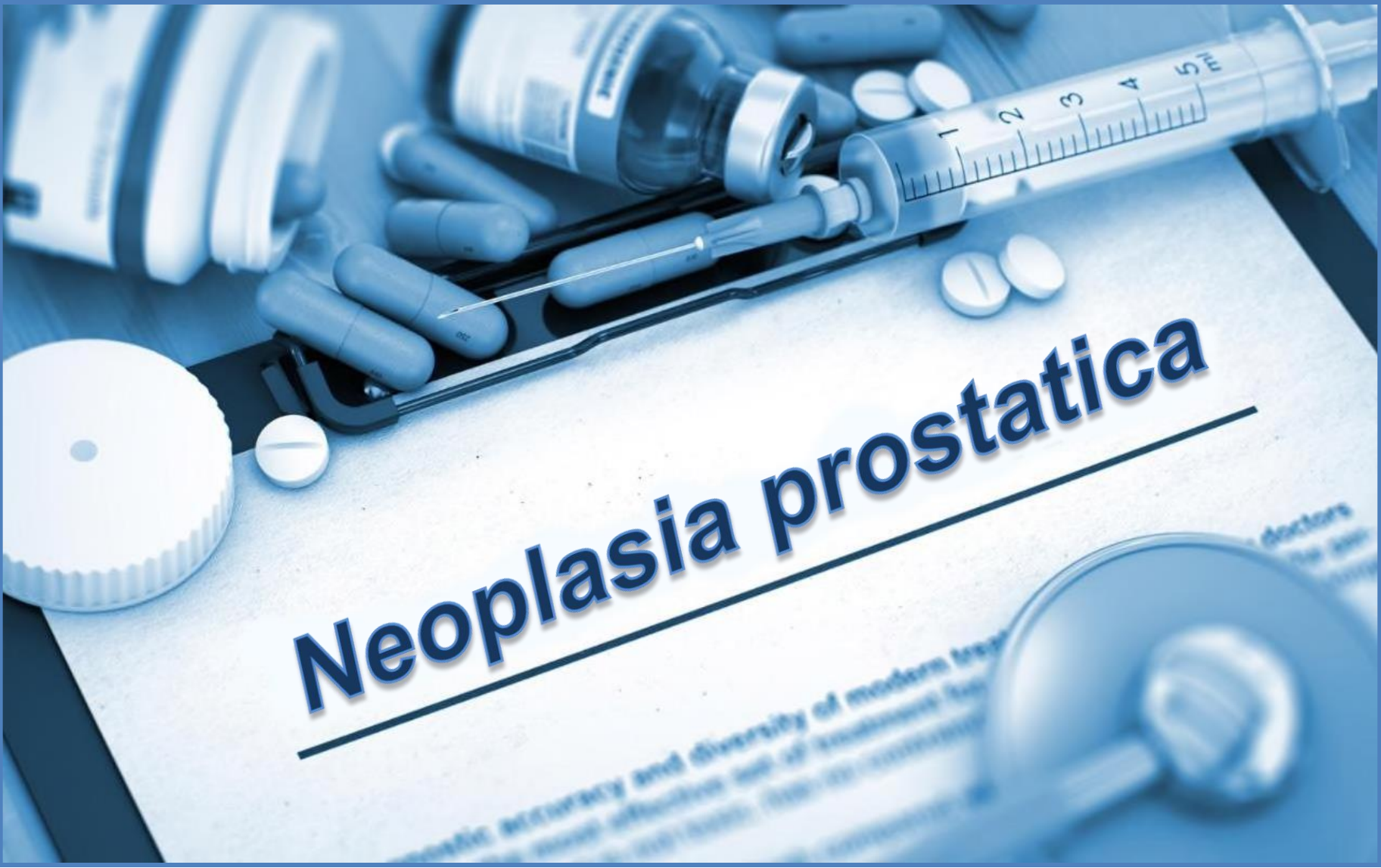

Neoplasia prostatica

Prostatectomia radicale retropubica



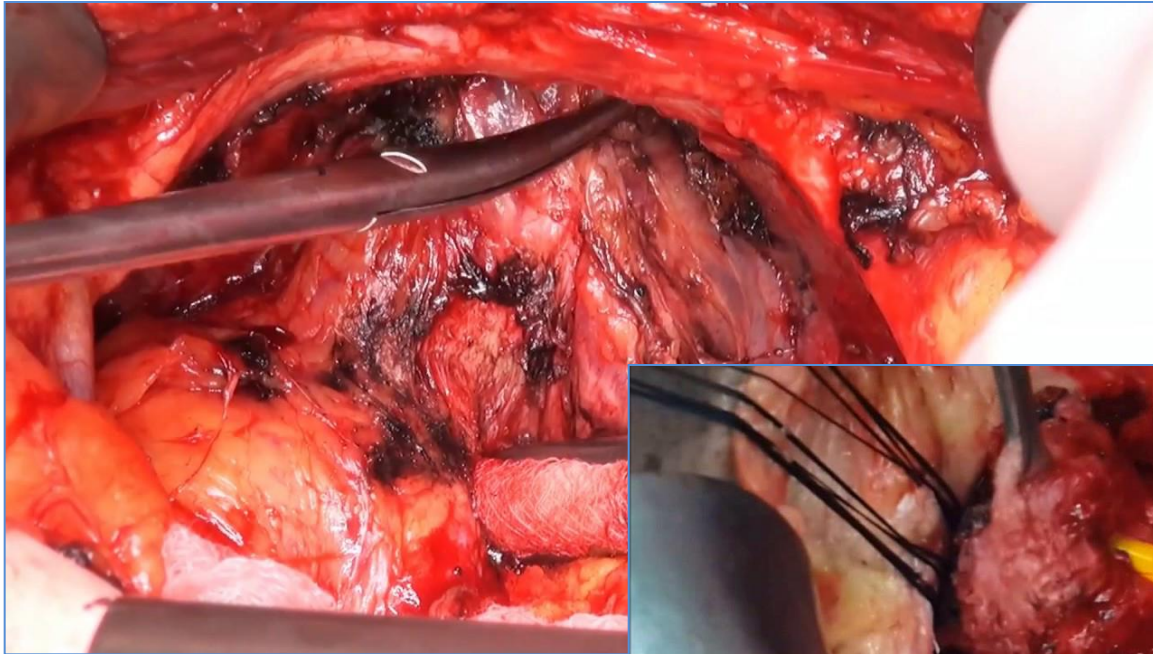

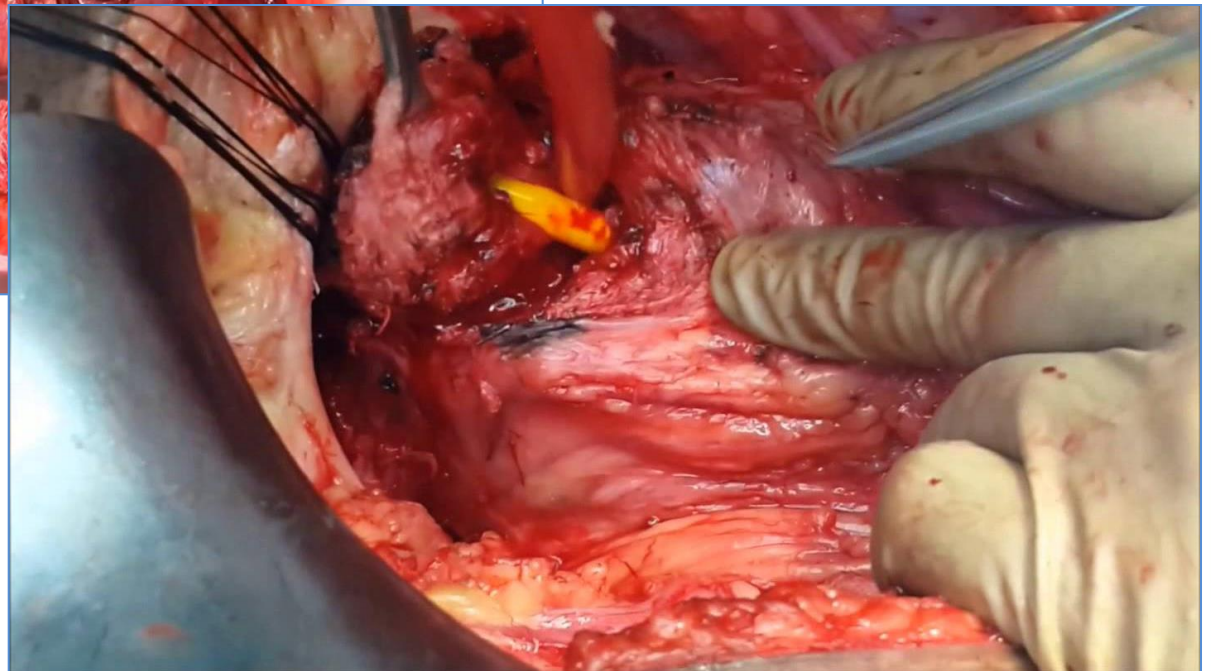

Prostatectomia radicale anatomica



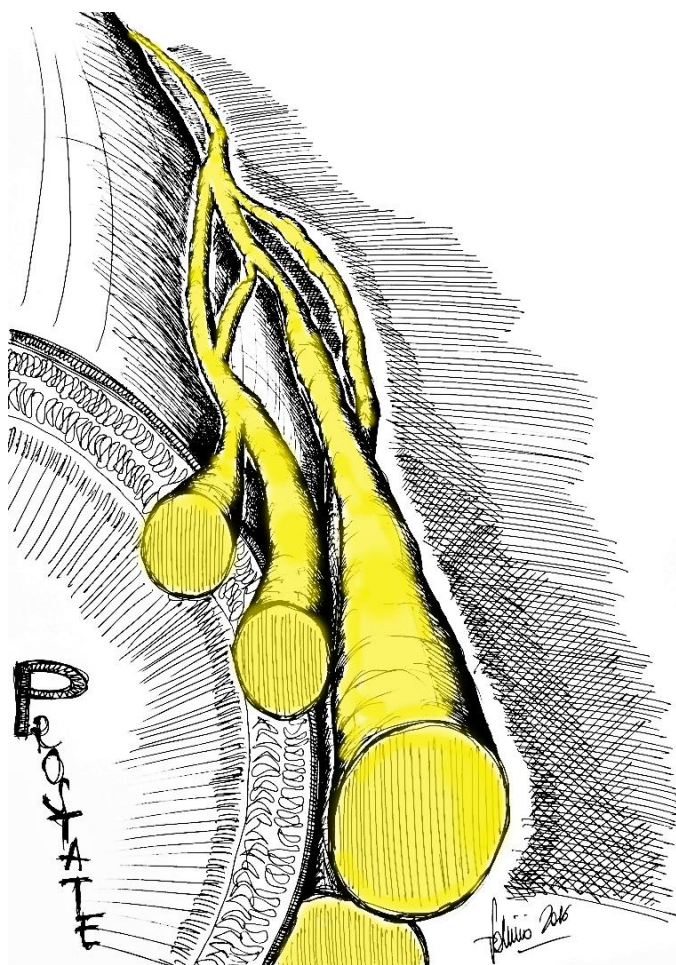

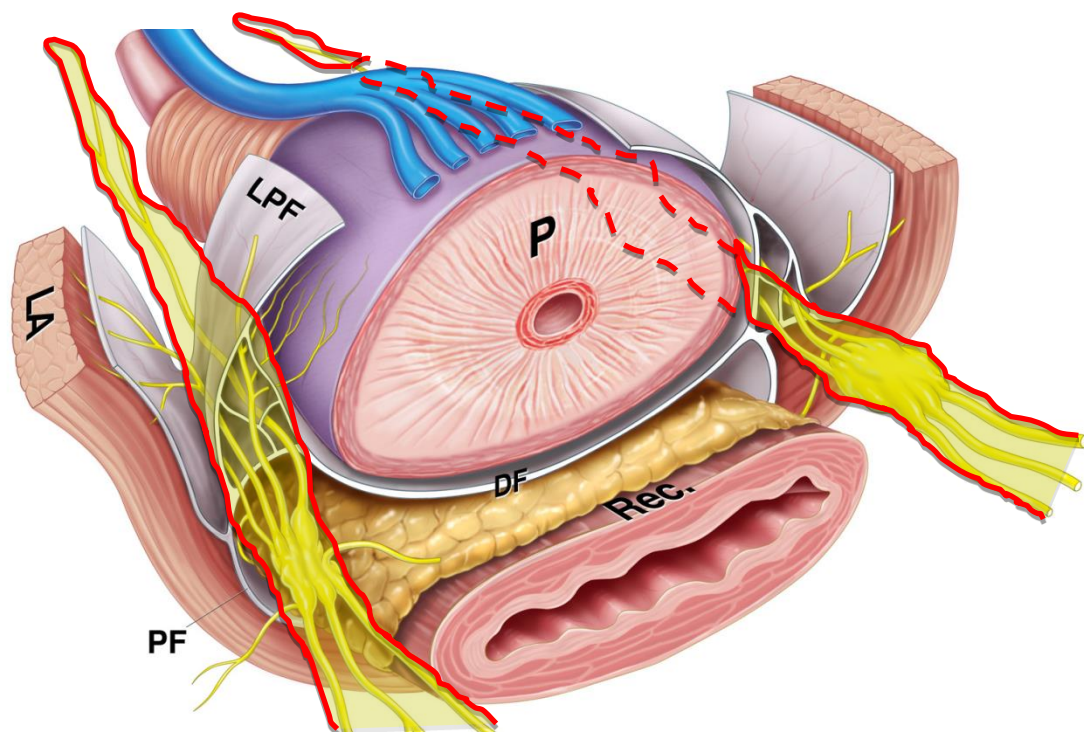

Prostatectomia radicale robotica



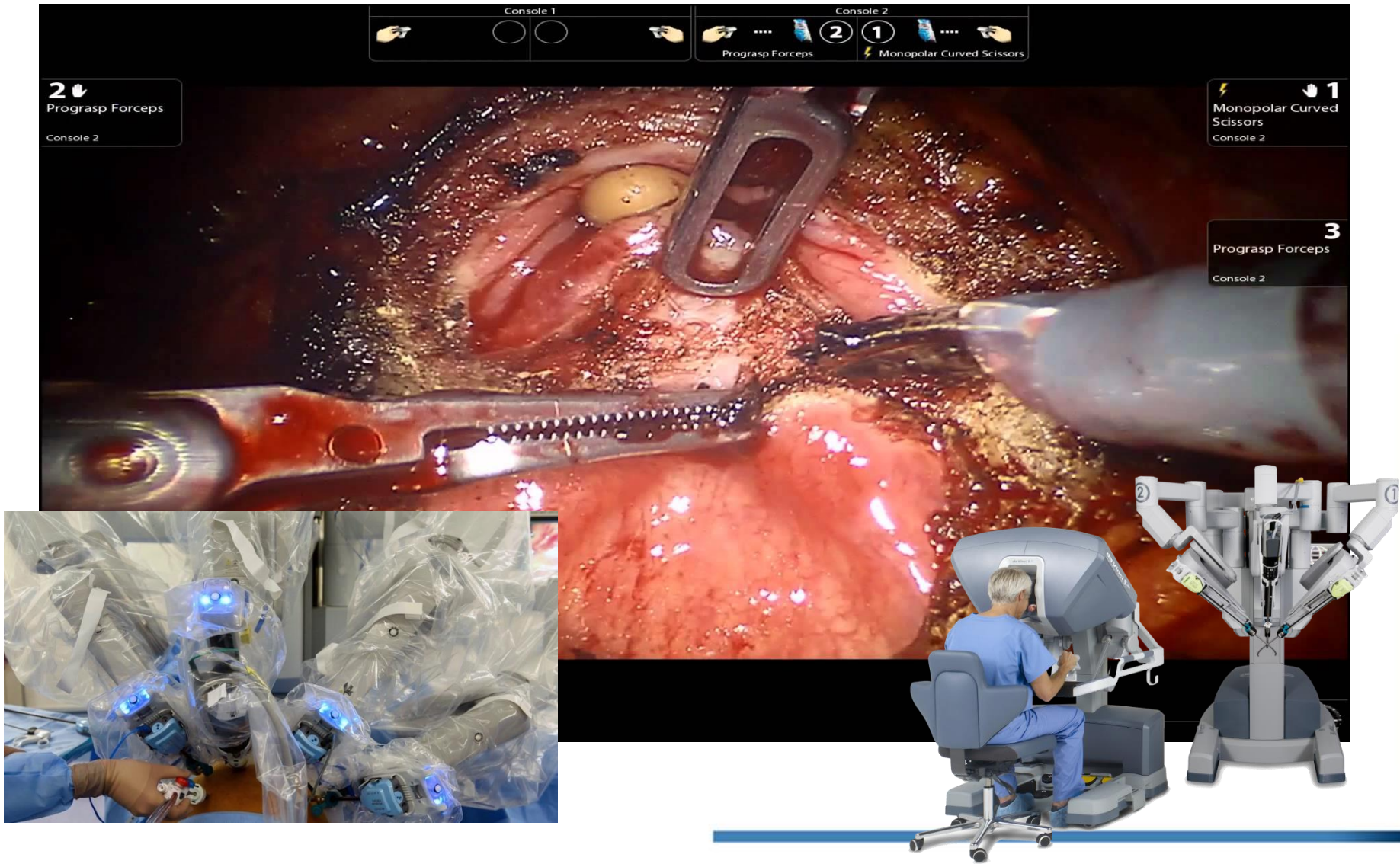

Terapie focali - HIFU



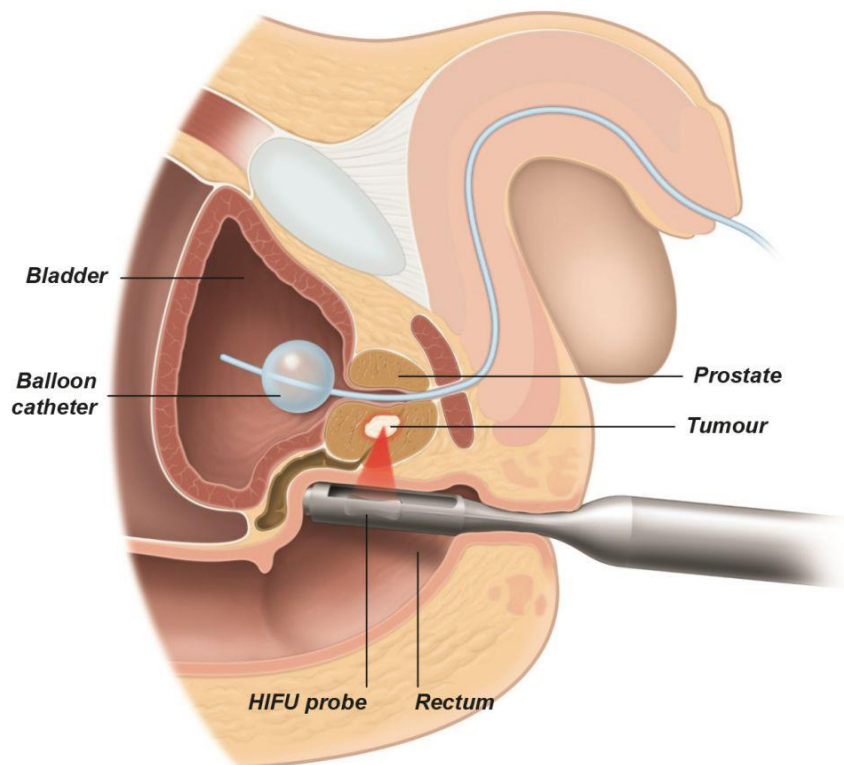

© 2017 patients.uroweb ALL RIGHTS RESERVED



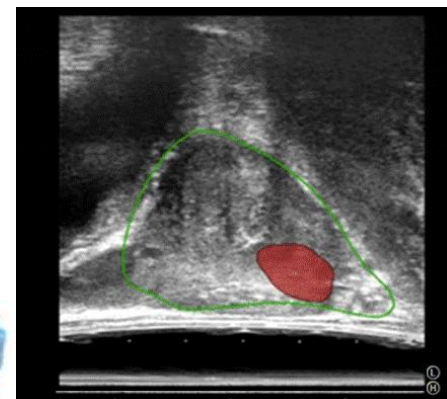

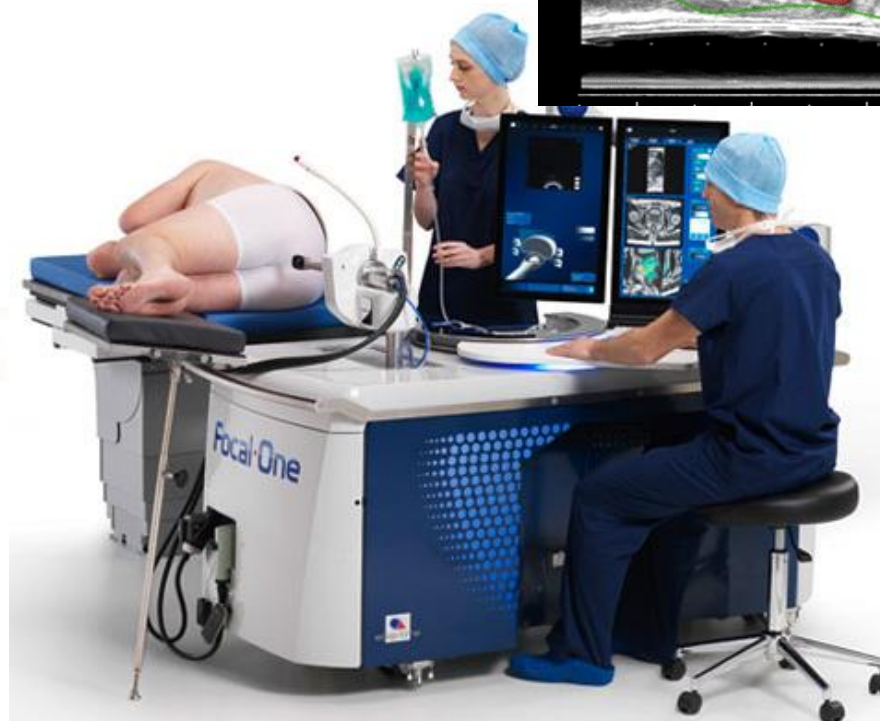

Terapie focali - Crioterapia

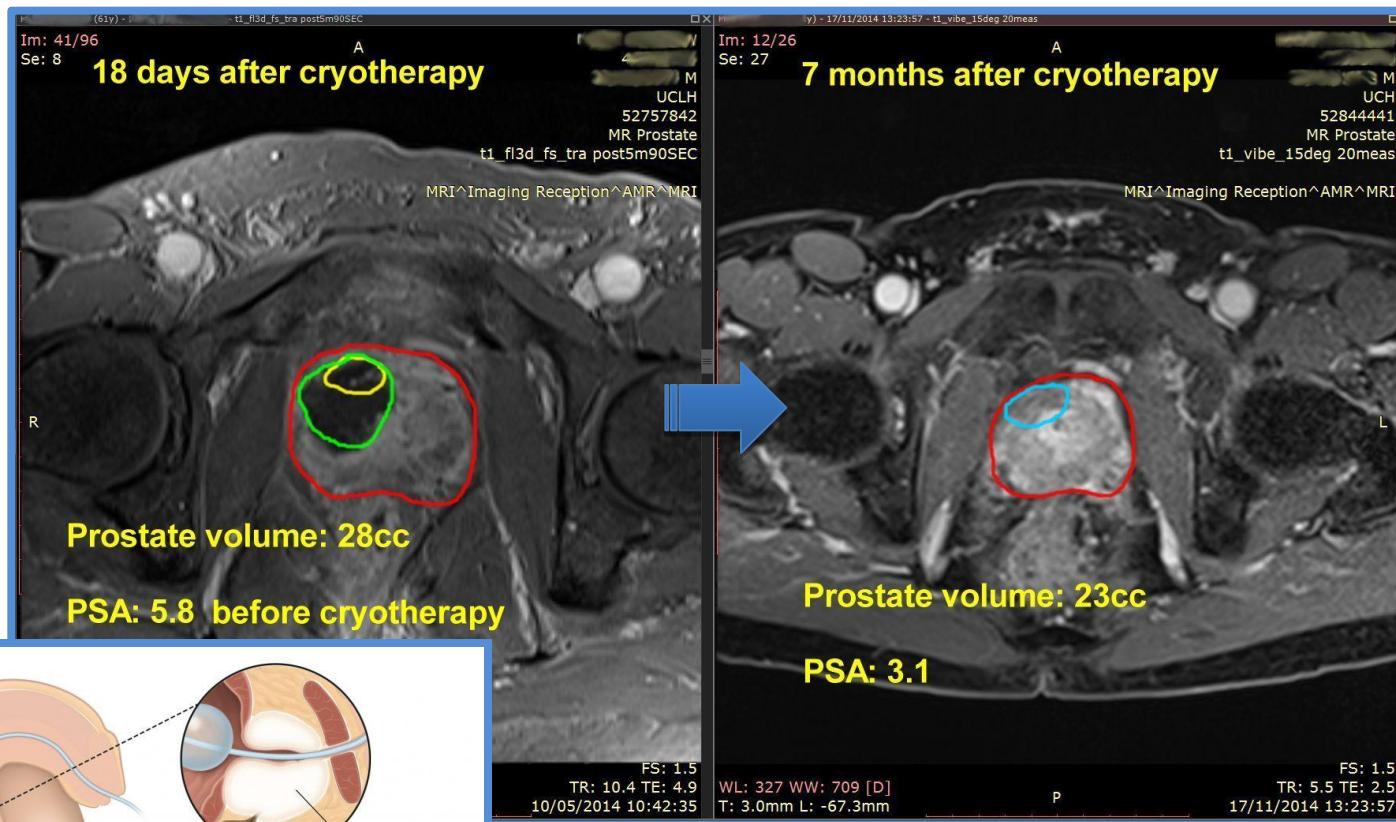

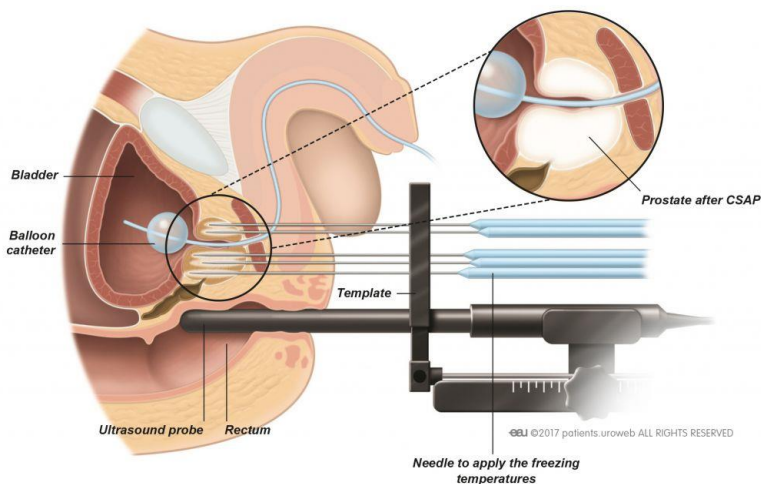

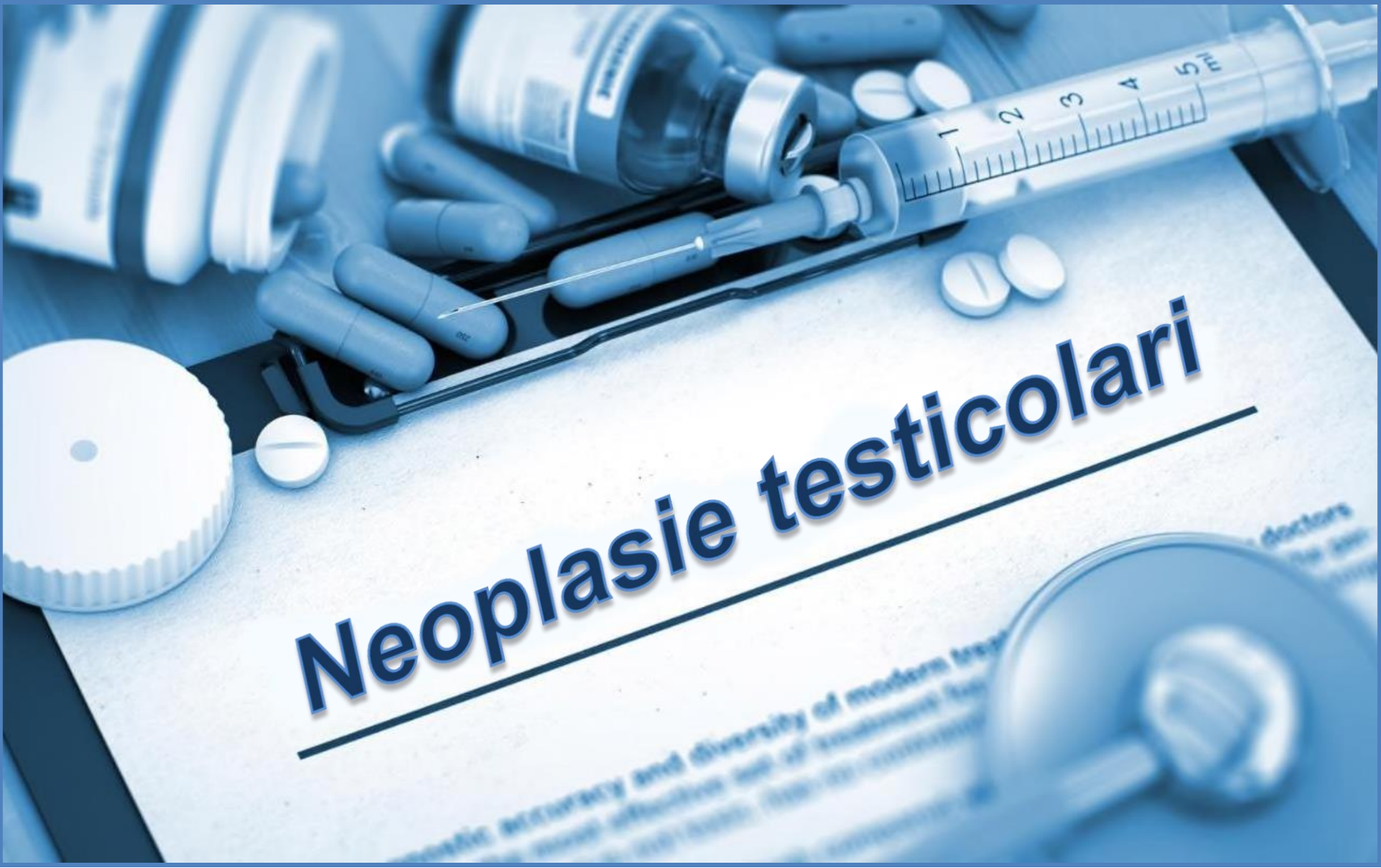

Neoplasie testicolari

Orchiectomy

Orchiectomy radicale



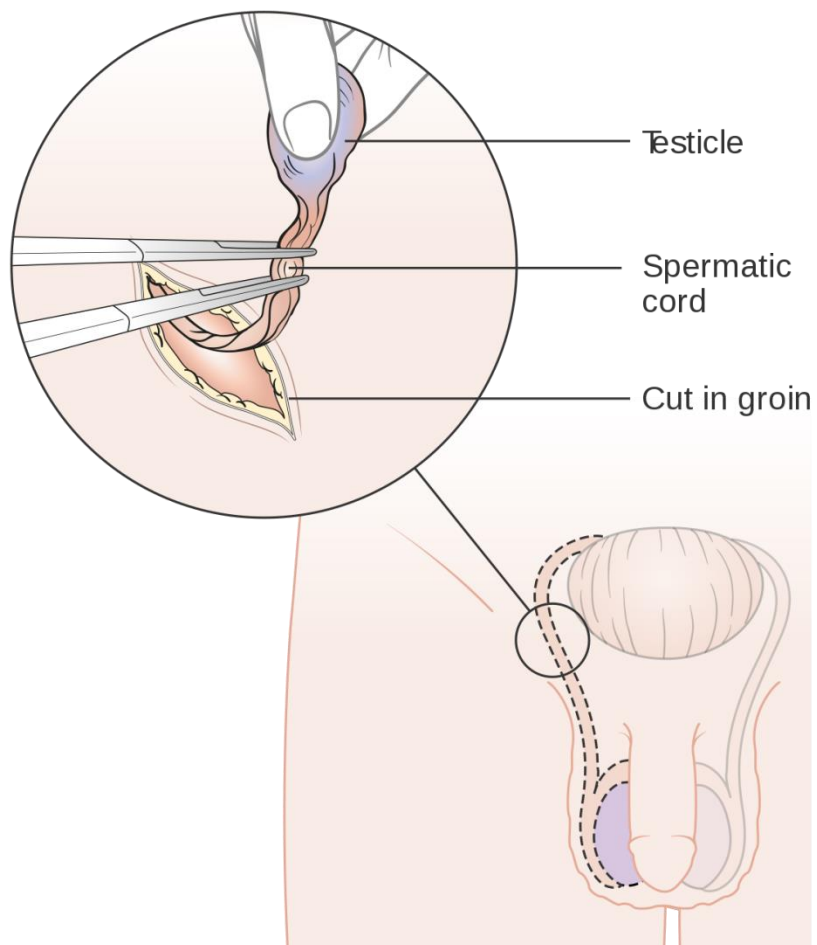

Orchiectomy parziale

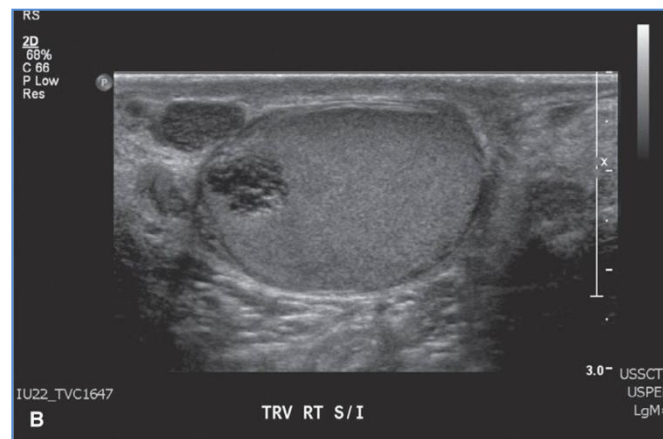

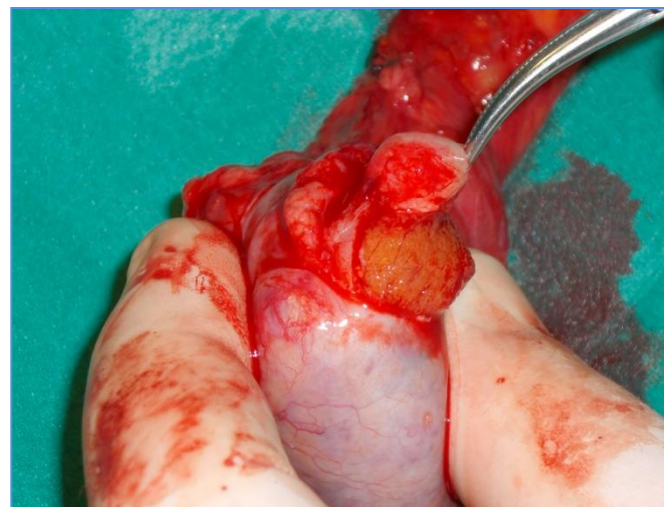

Linfoadenectomia retroperitoneale

Open

Laparoscopica

Robotica



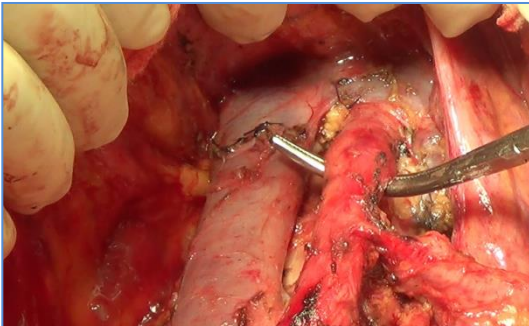

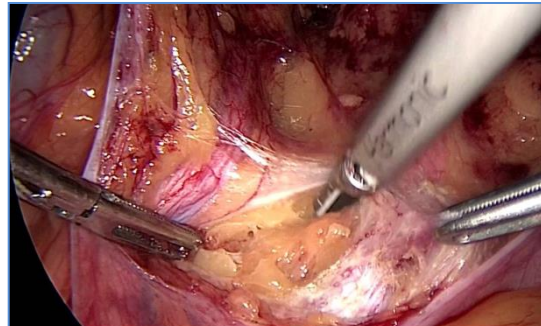

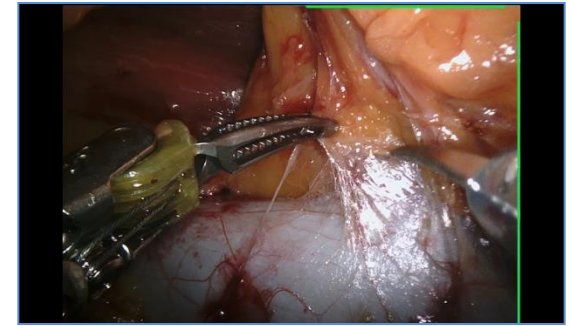

Calcolosi

Calcolosi renale



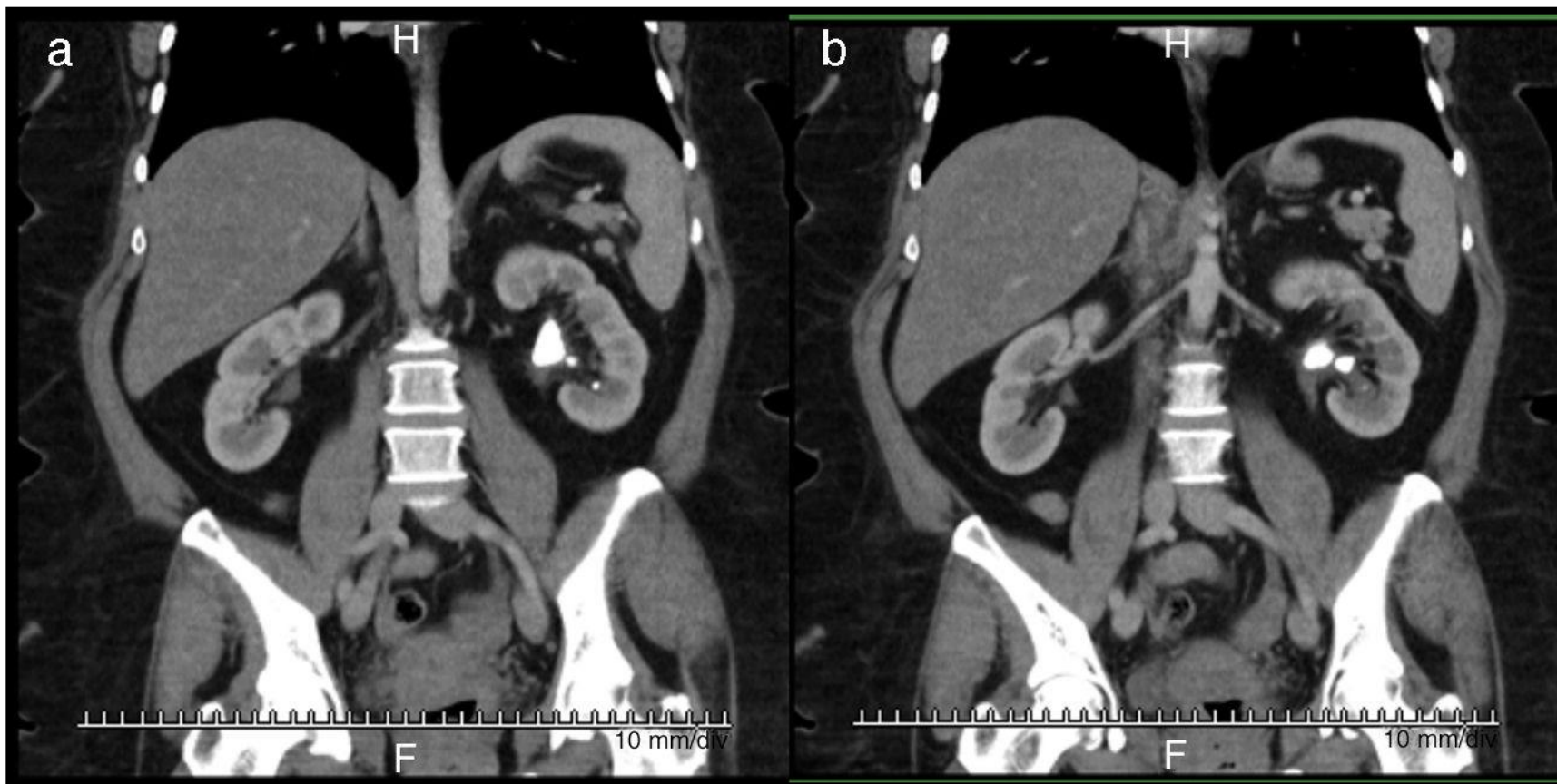

Nefrolitotomia

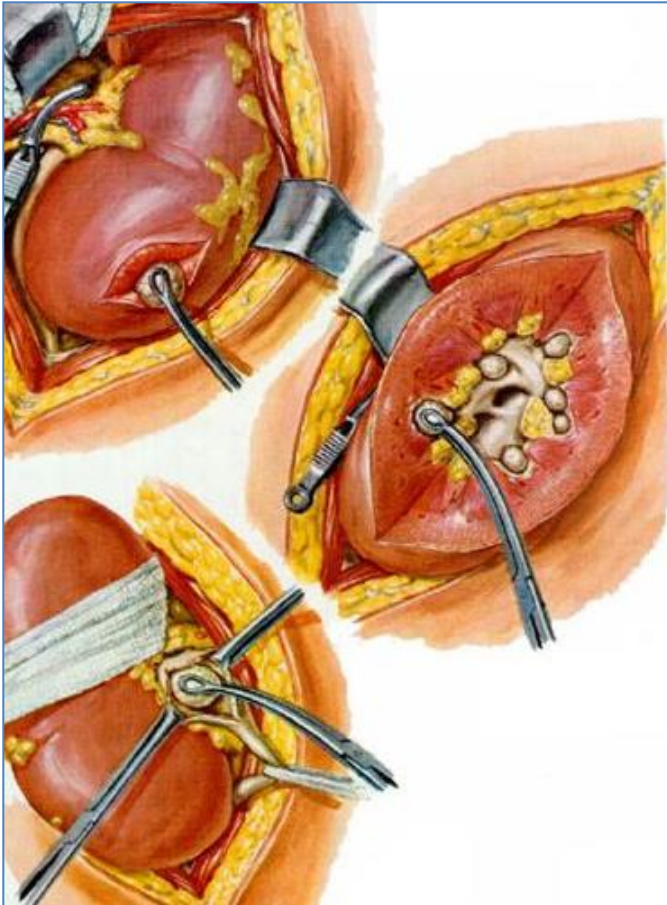

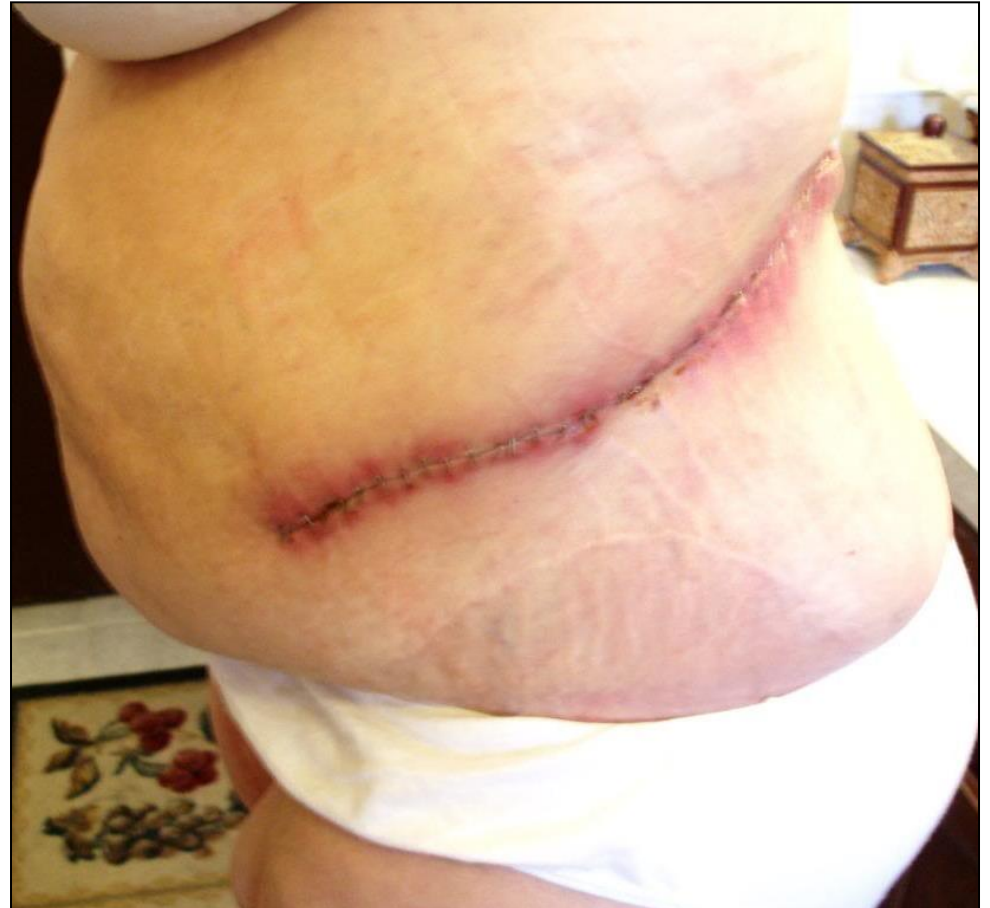

Nefrolitotrissia percutanea



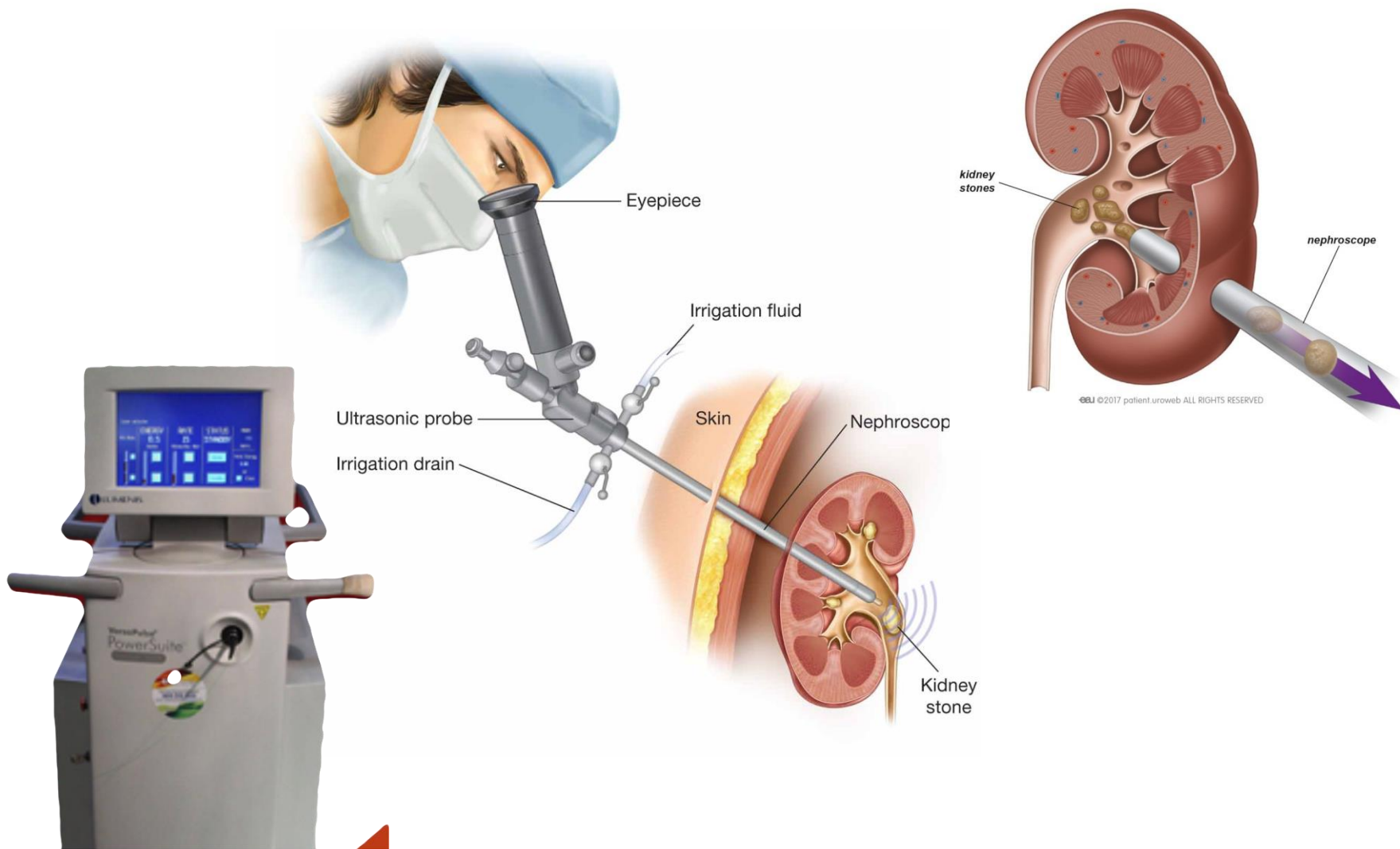

Nefrolitotrissia percutanea

Miniperc



Microperc

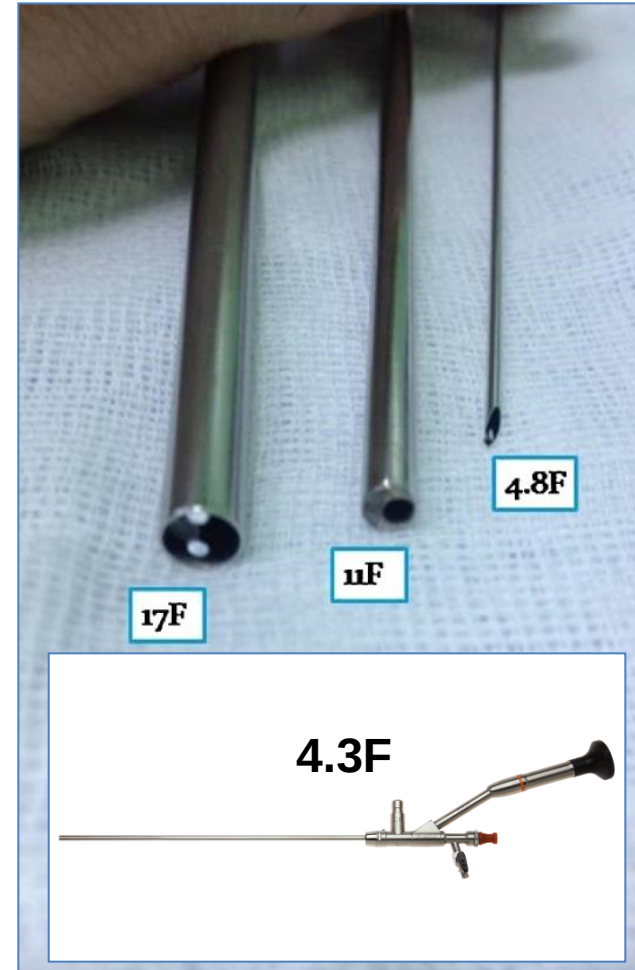

Litotrissia endoscopica



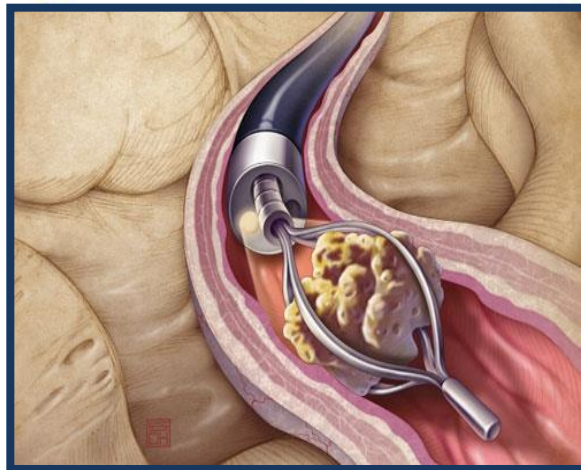

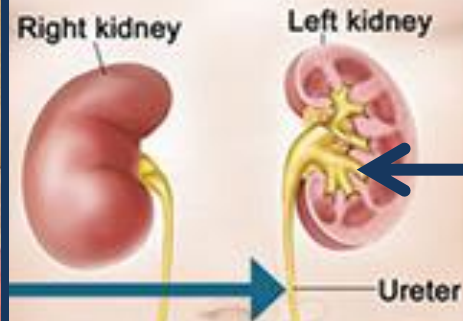

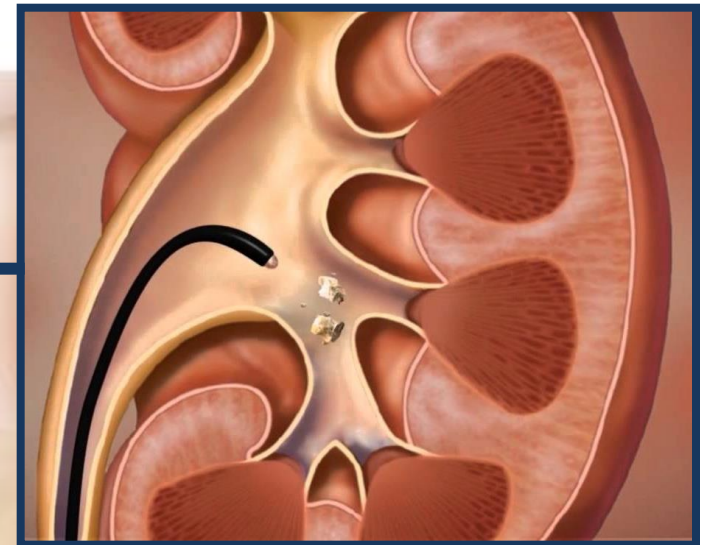

Ureteroscope



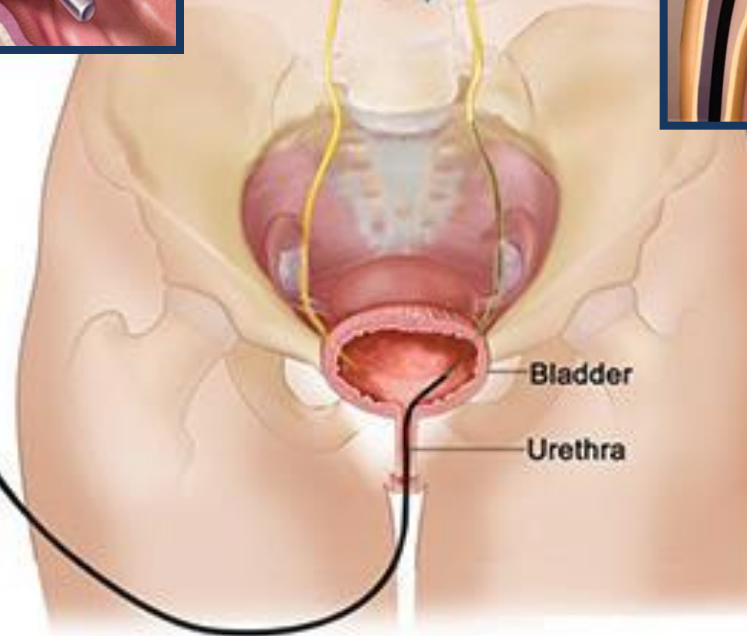

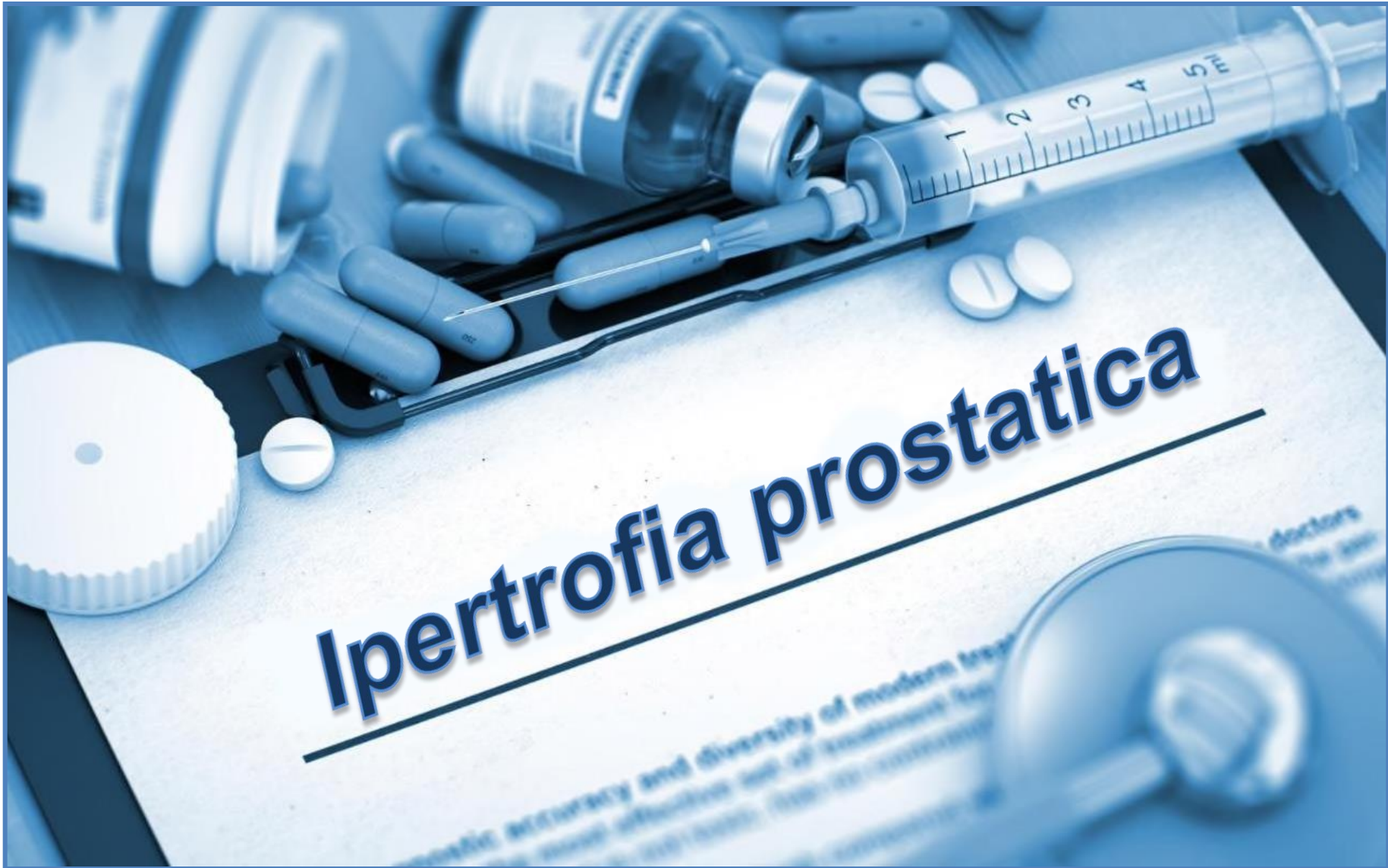

Iperтроfia prostatica

Adenomectomia open



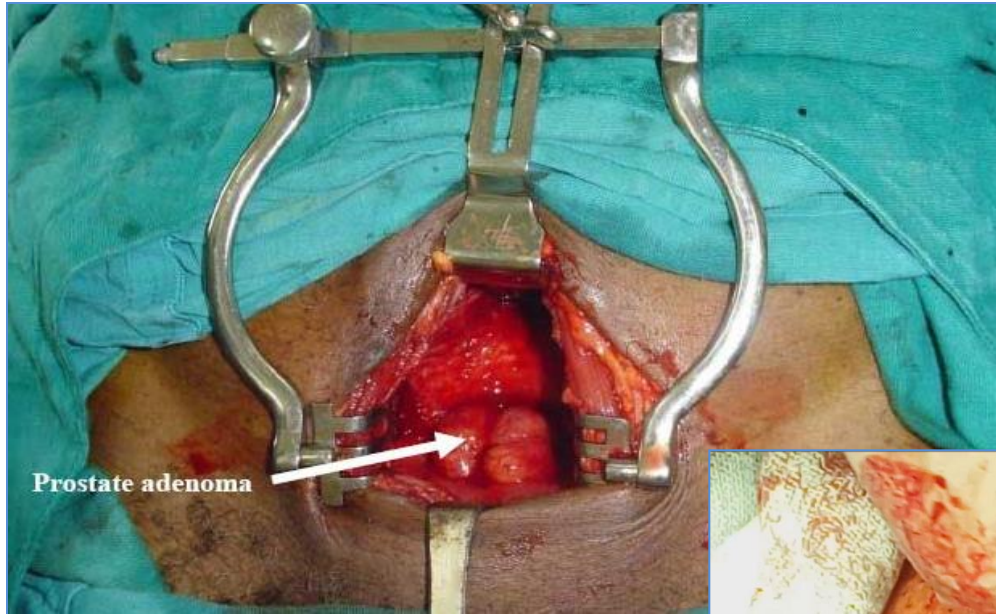

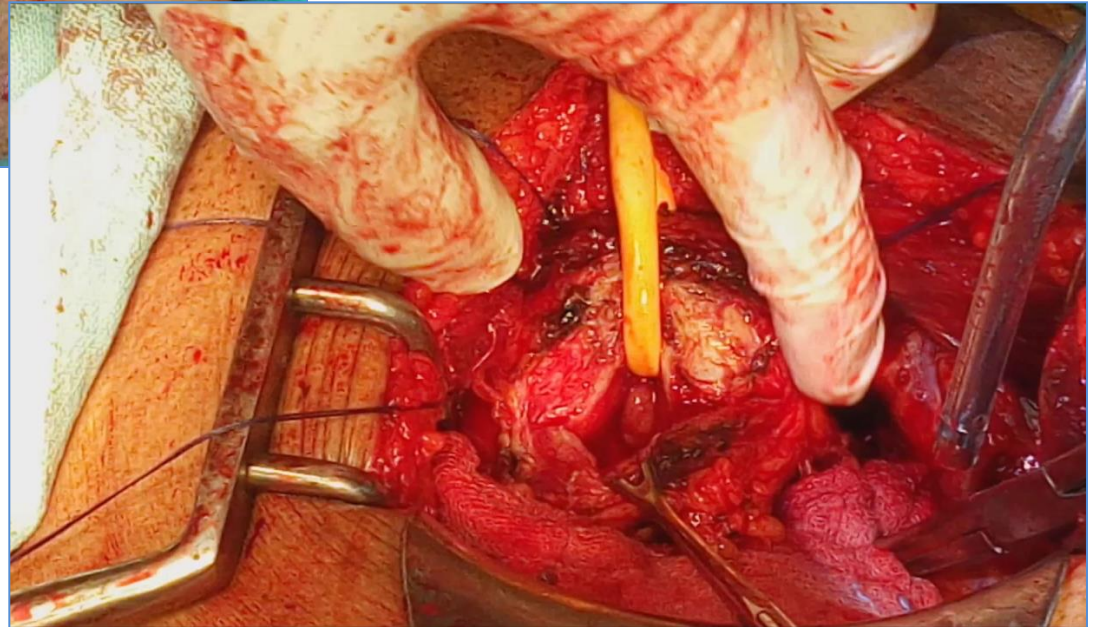

TURP



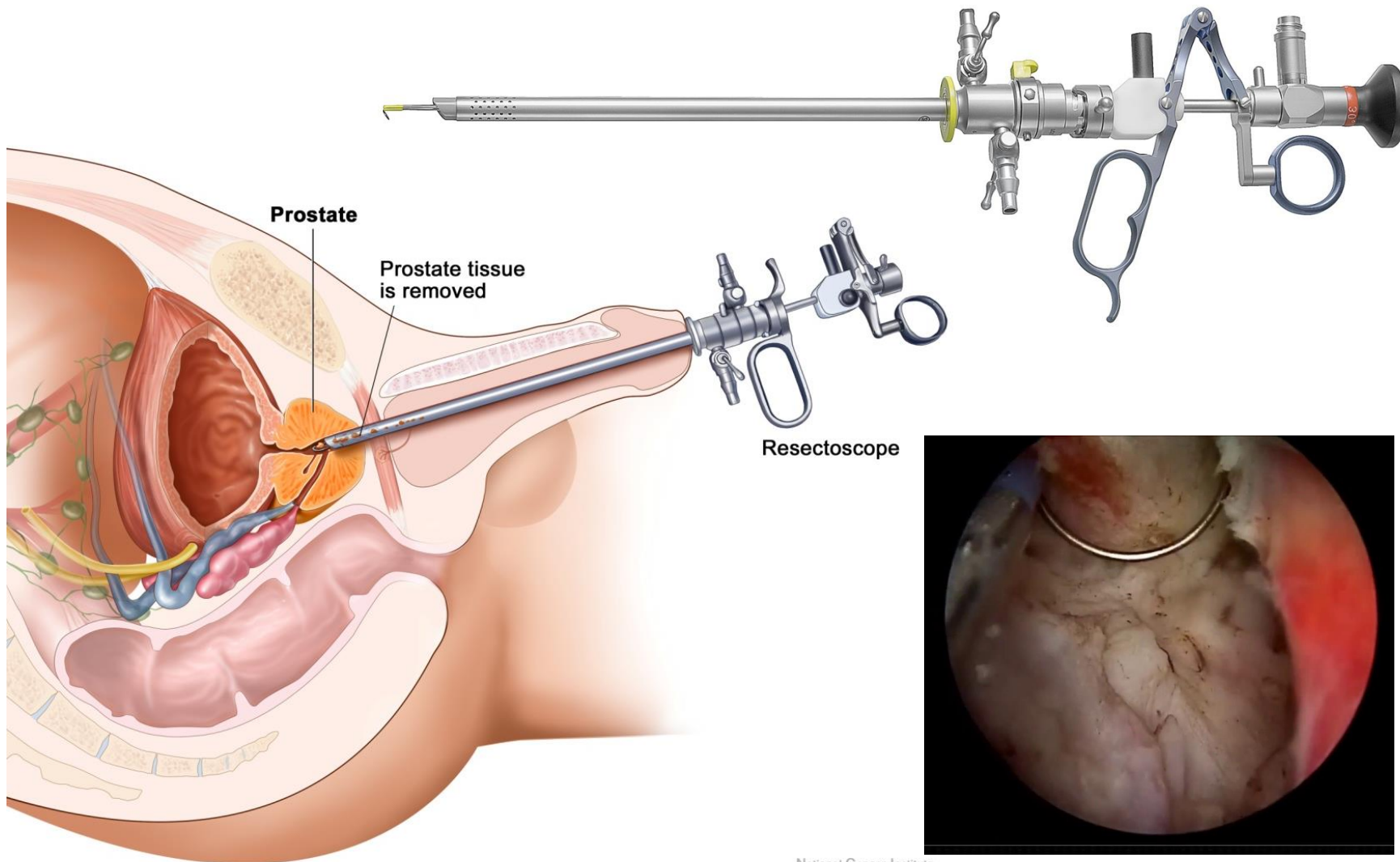

Holep



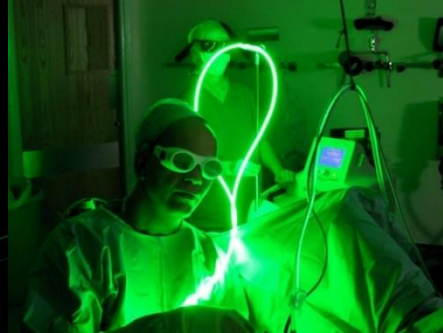

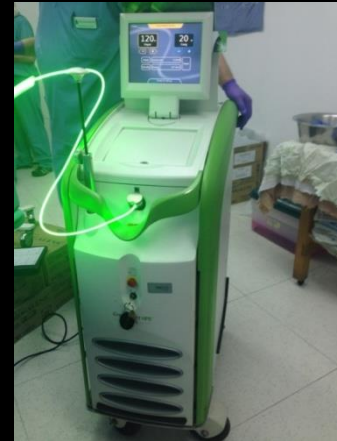

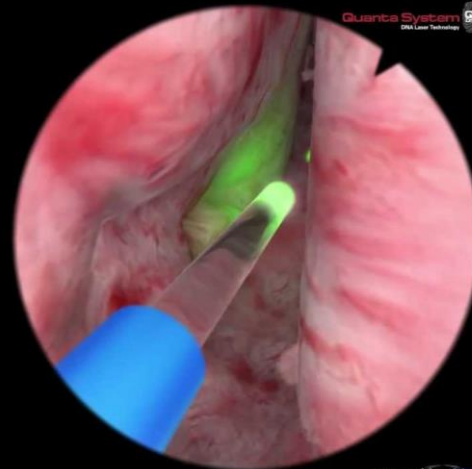

Quanta System
9.1
916 Laser Technology

powered by VIRTUA-MED

Termoablazione

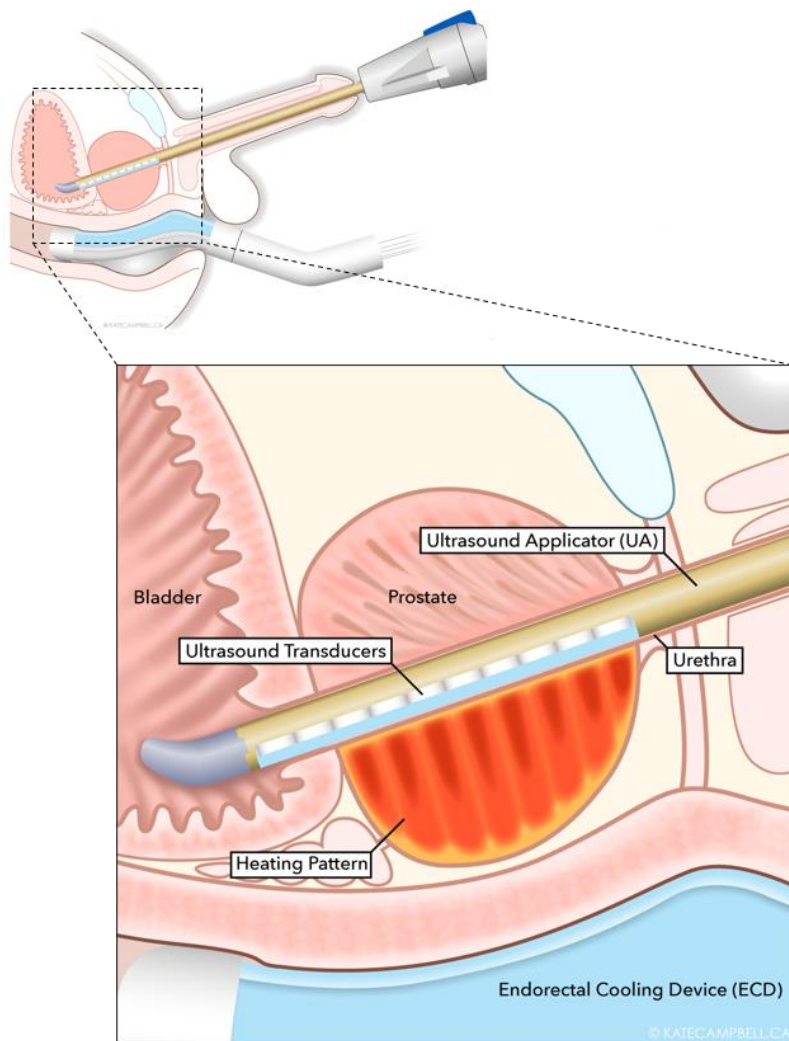

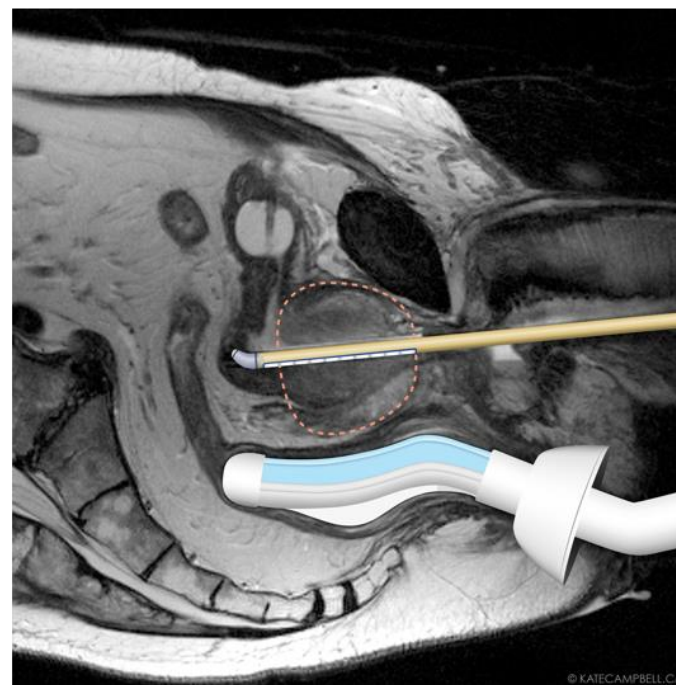

Stenosi uretrali

Uretrotomia interna

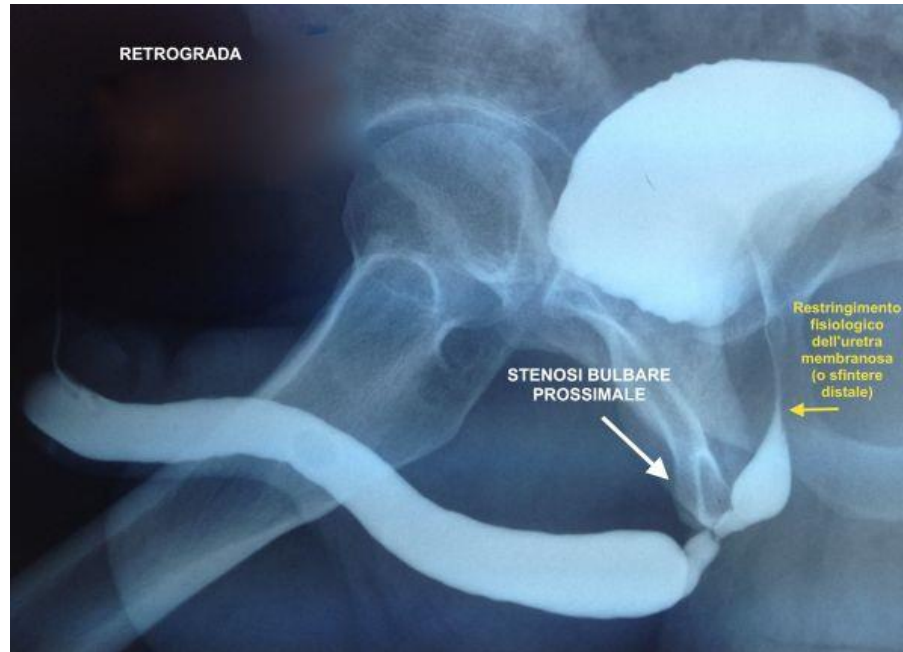

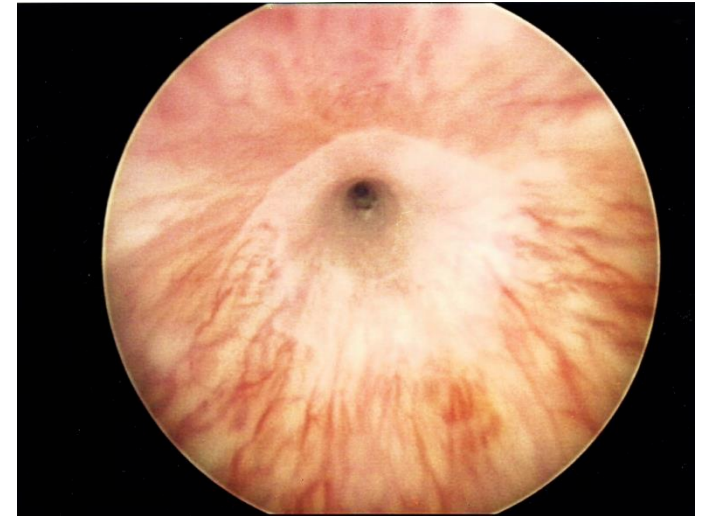

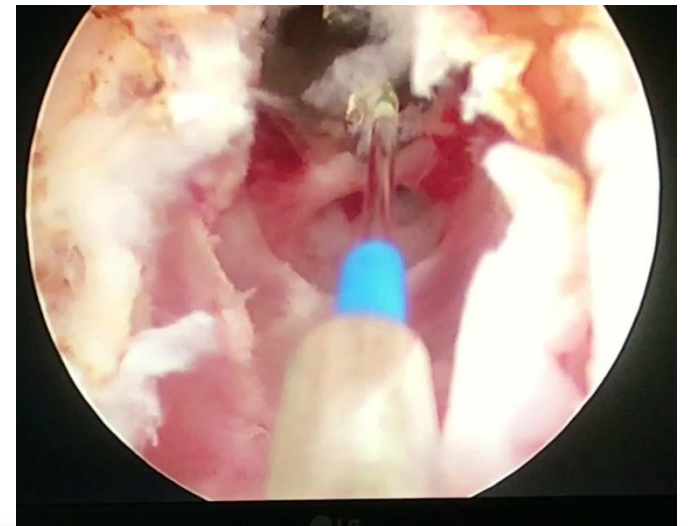

Uretroplastica con lembo buccale



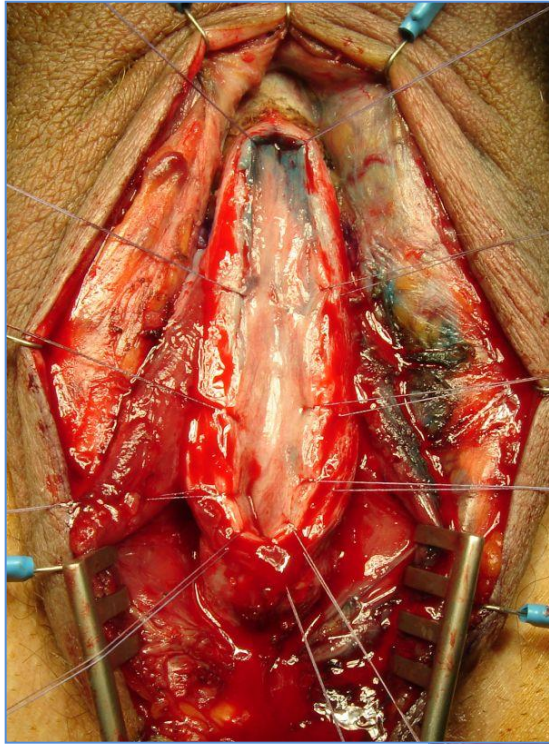

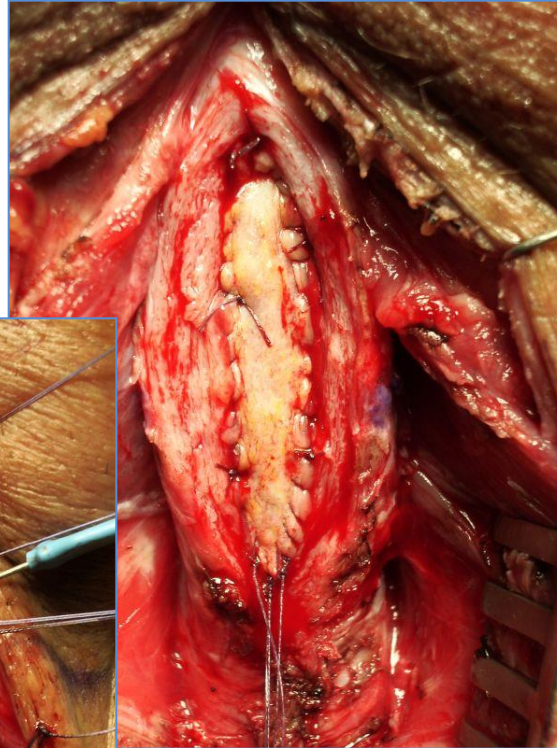

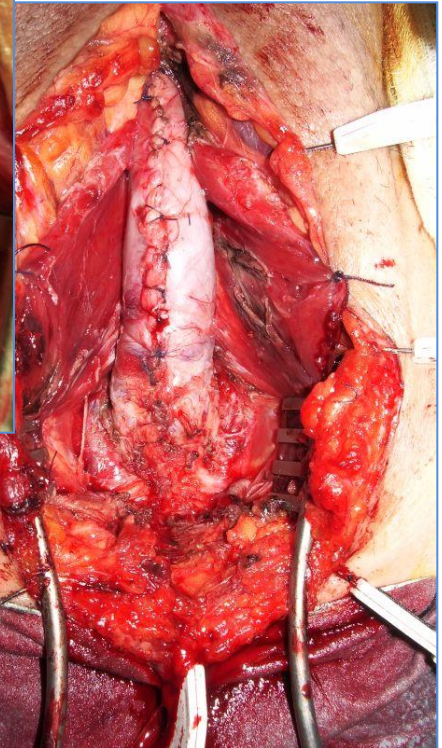

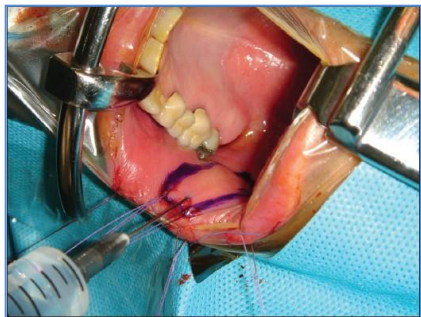

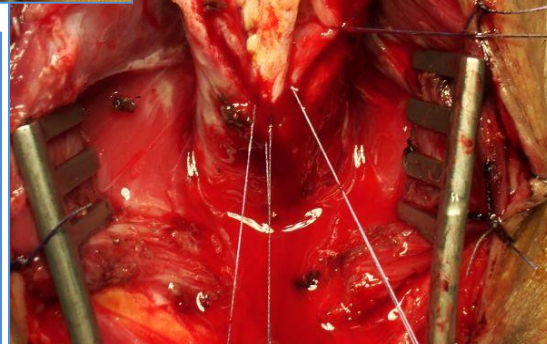

Uretroplastica

Graft autologo ingegnerizzato (MukoCell®)

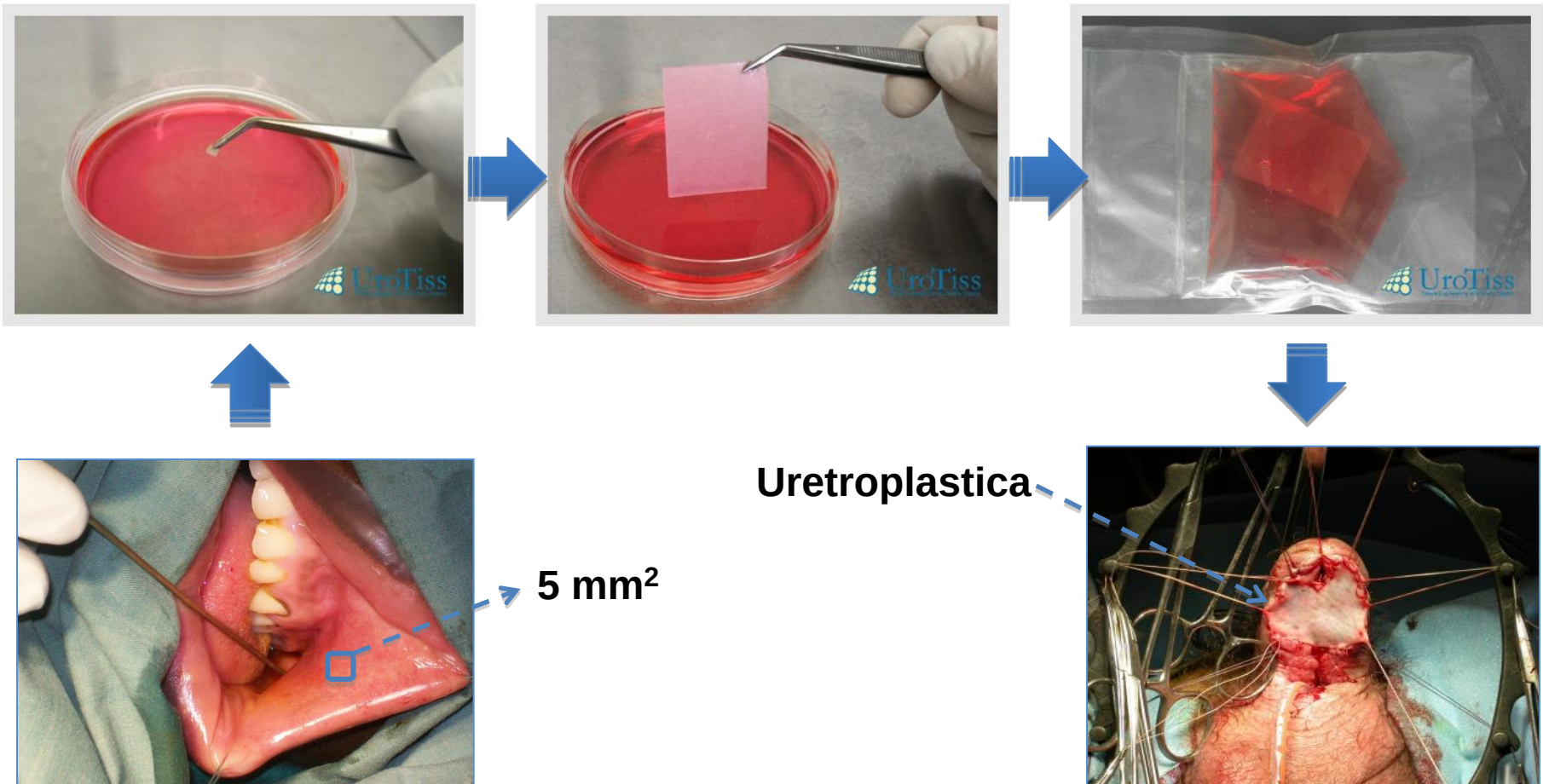

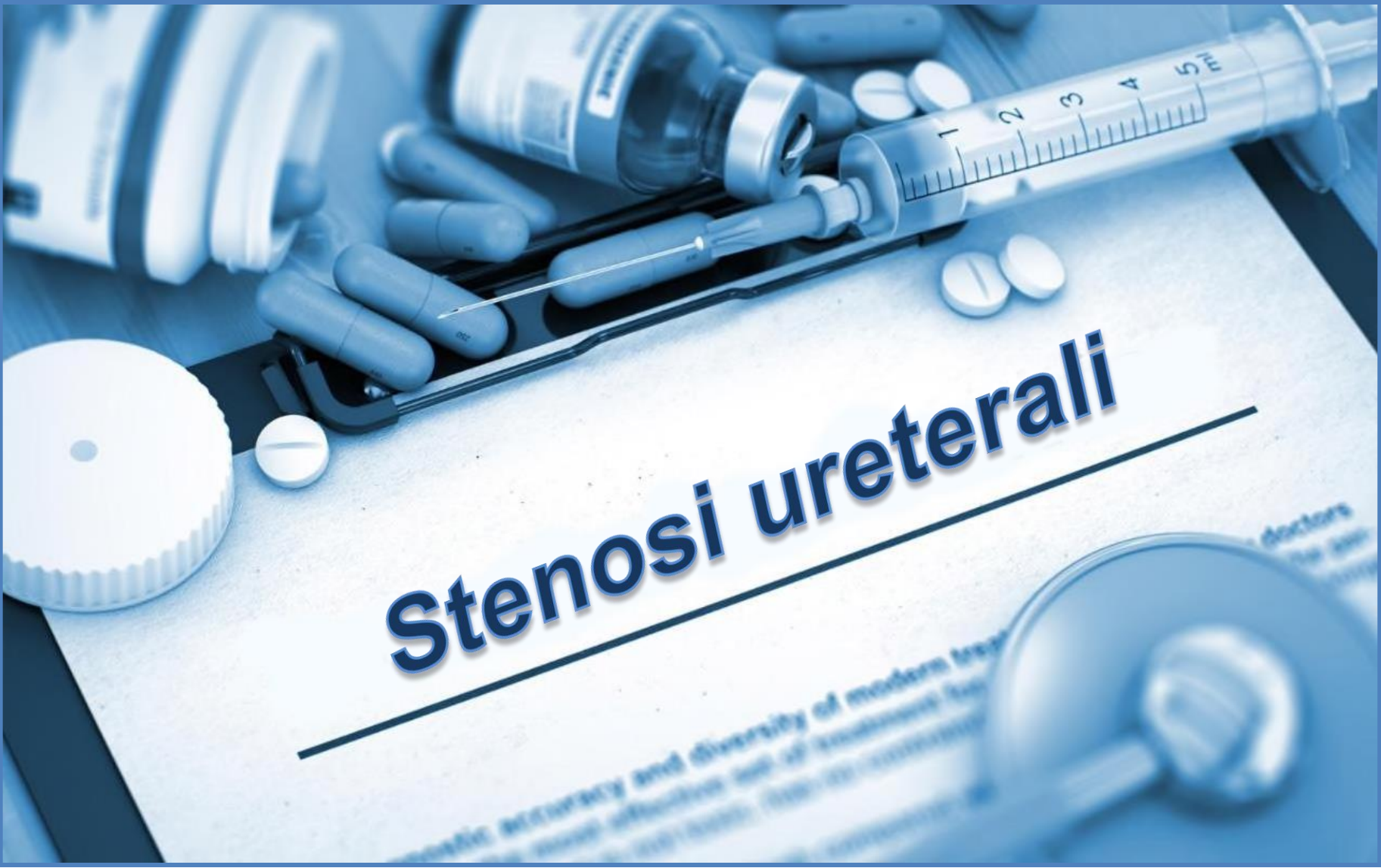

Stenosi ureterali

Chirurgia ricostruttiva

Bladder-psoas hitch



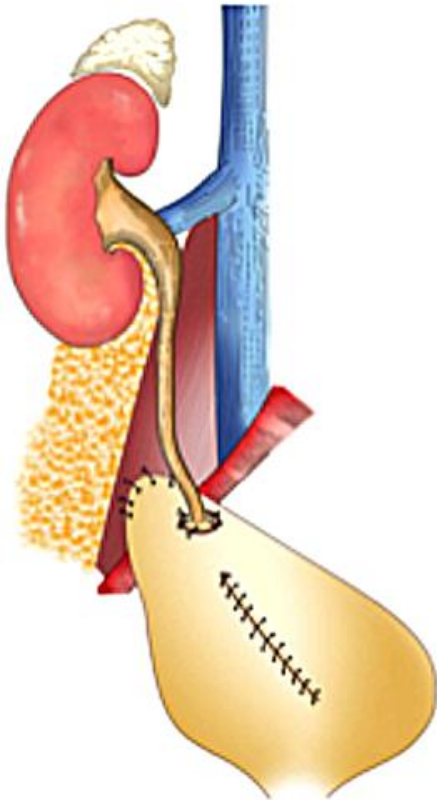

Boari flap



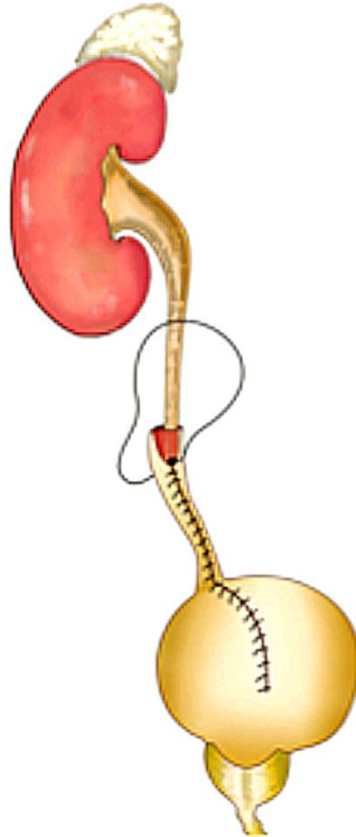

Sostituzione ileale



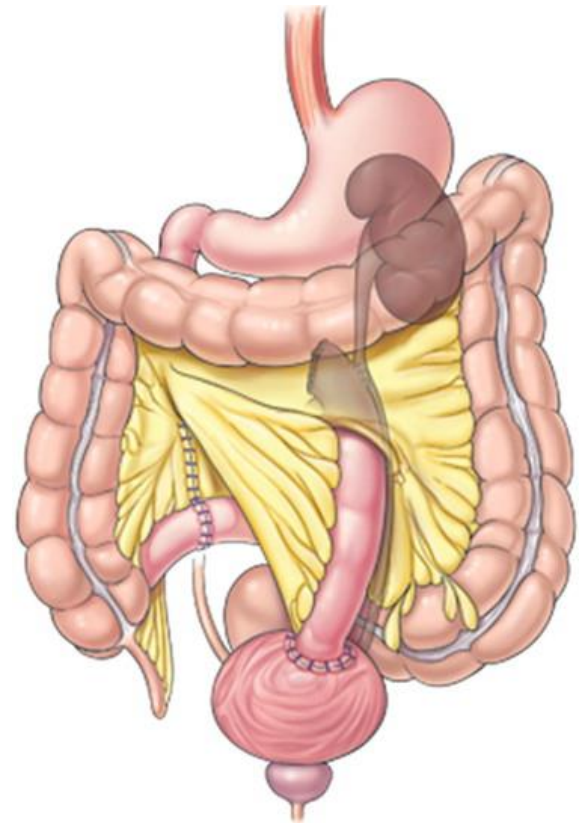

Stents a lunga permanenza

Allium Ureteral Stent



Resonance® Metallic Ureteral Stent



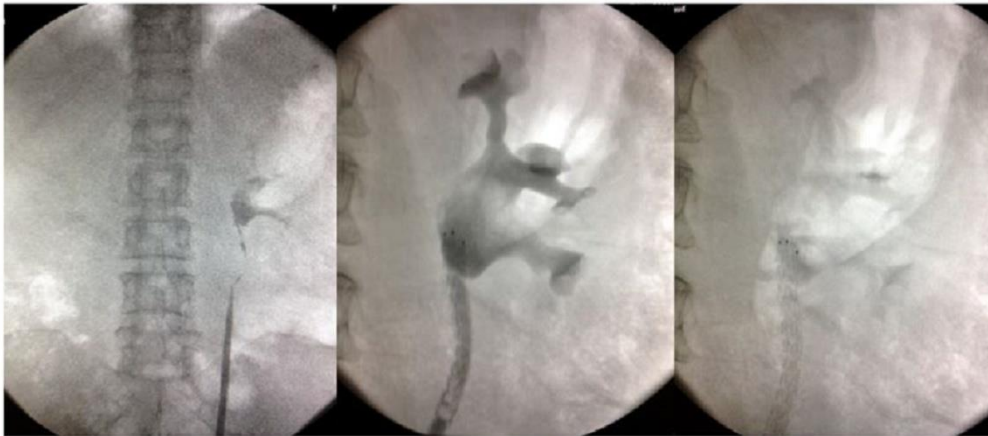

URS Stent - Before

URS Stent - 0 min

URS stent - 1 min



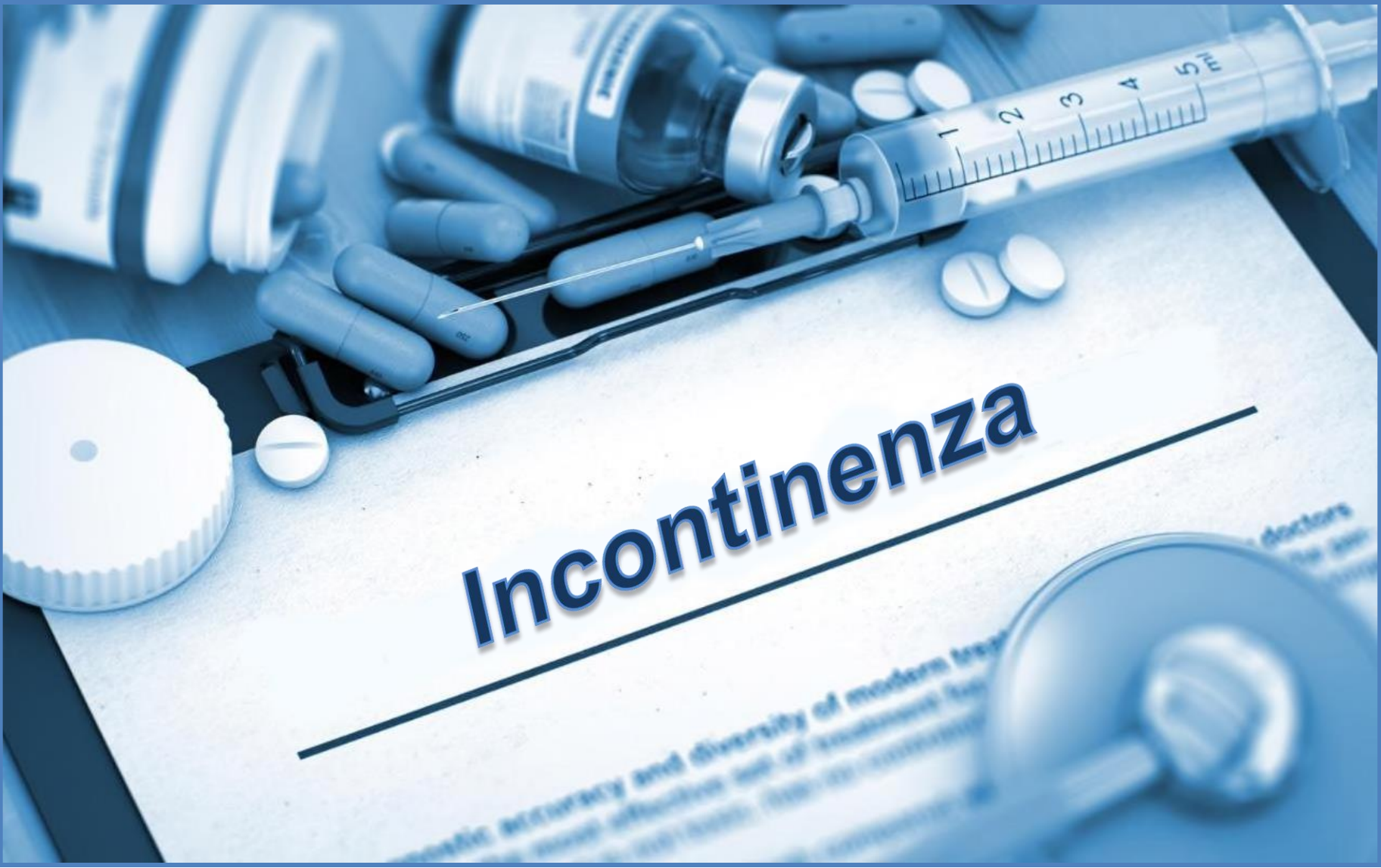

Incontinenza

Stress incontinence

Colposospensione sec. Burch



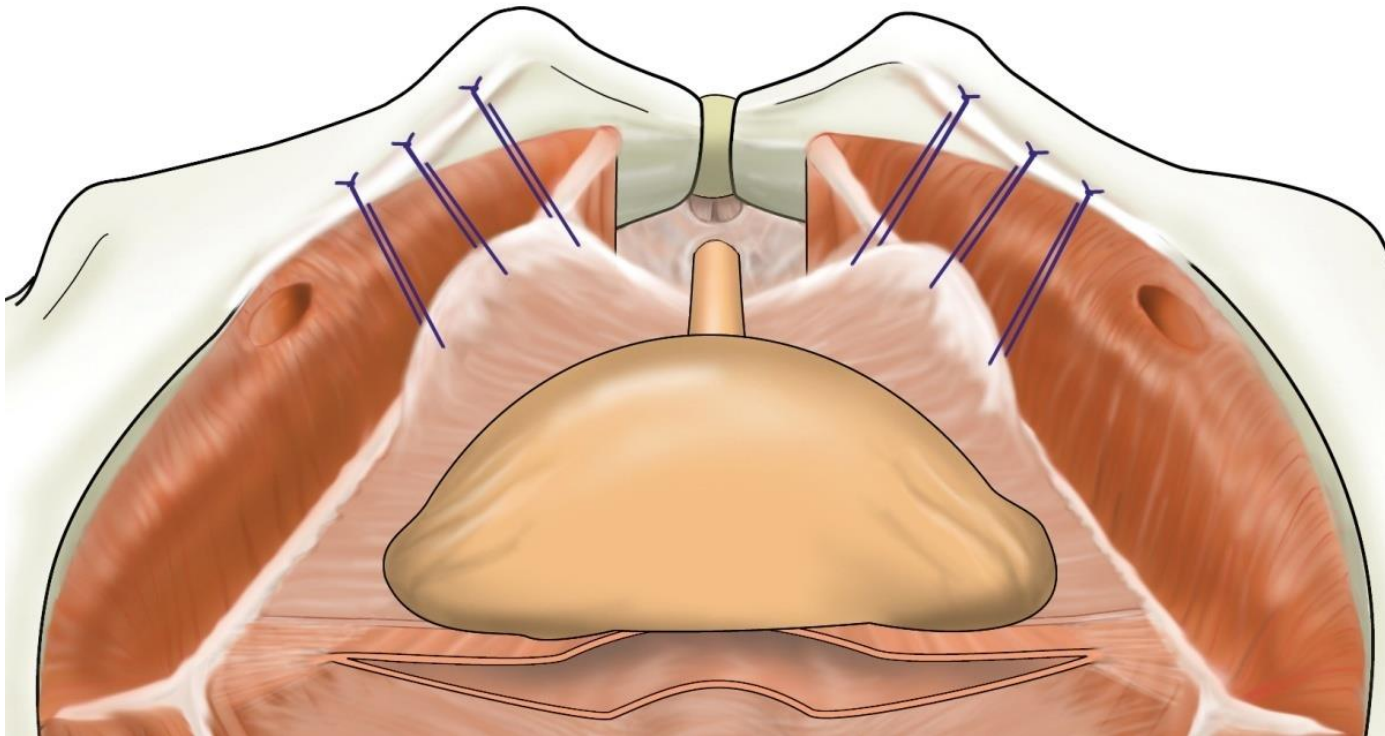

Stress incontinence

Bulking agents



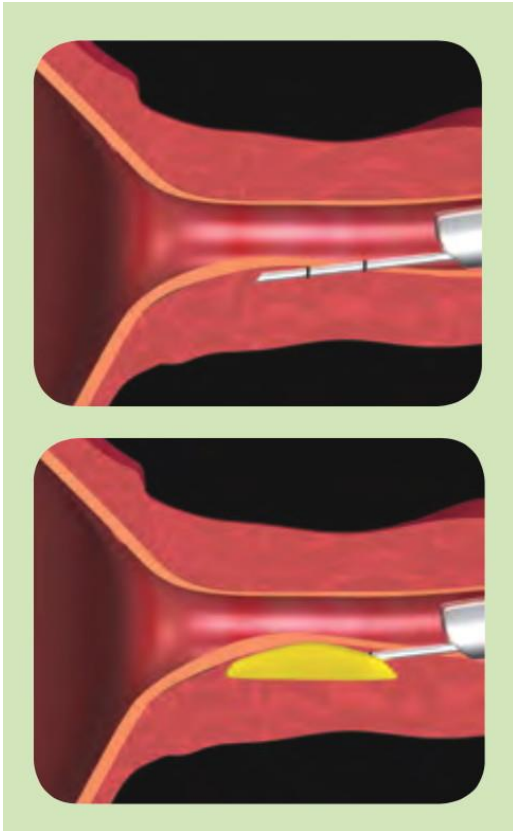

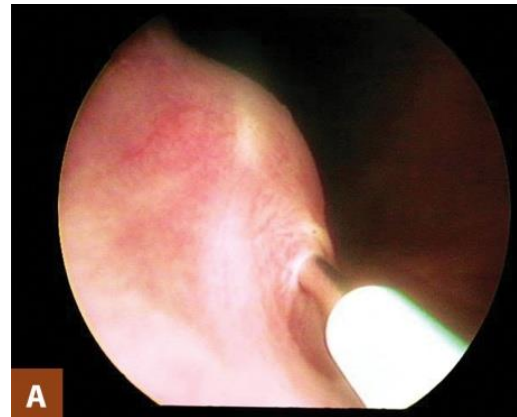

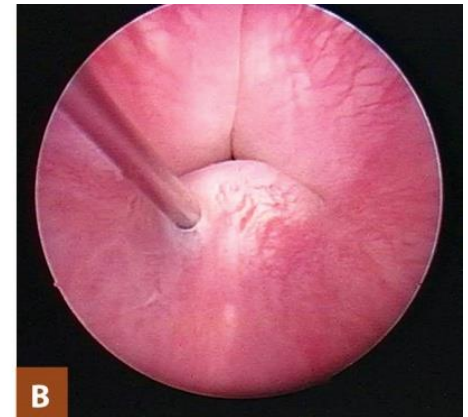

Stress incontinence

Sling mediouretrali

TVT

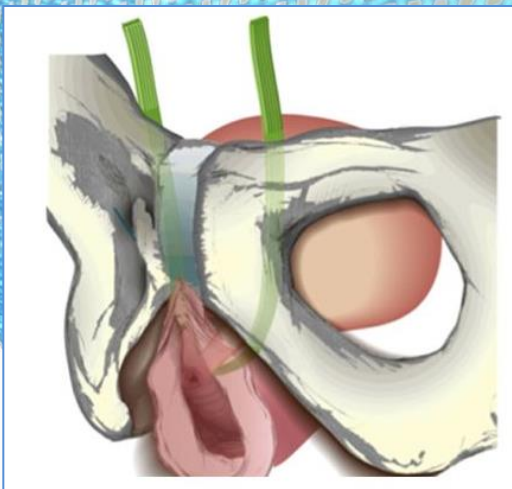

TOT



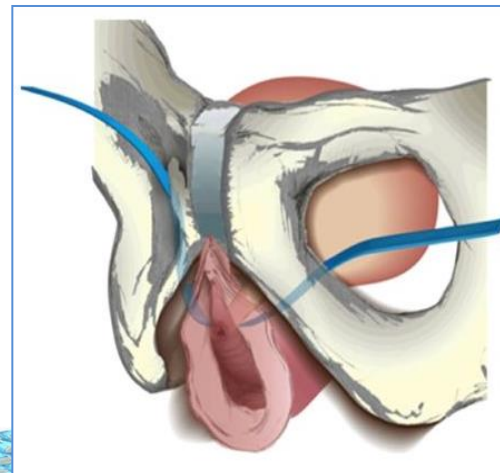

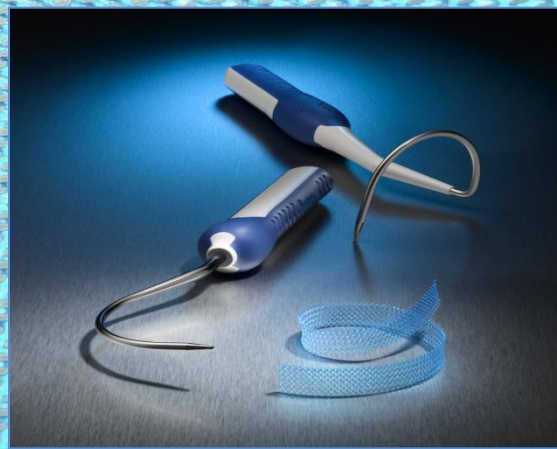

Stress incontinence

Minisling



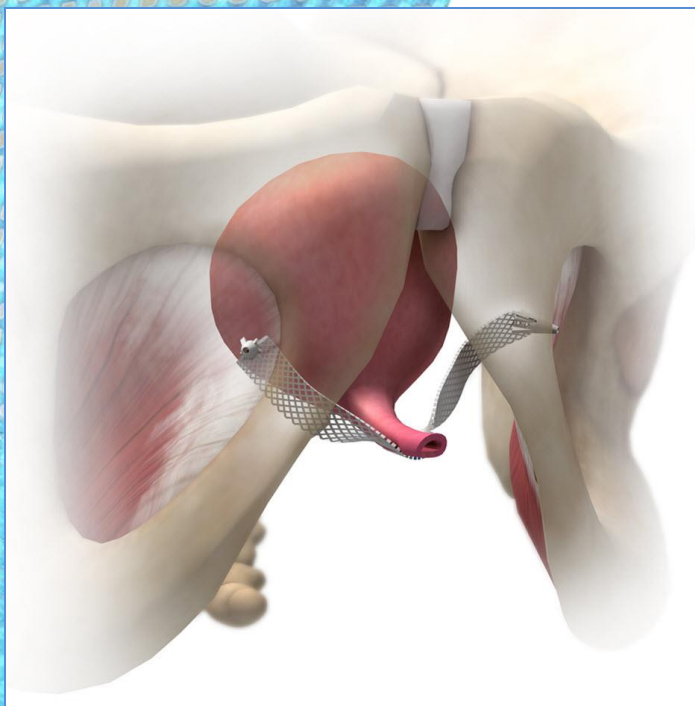

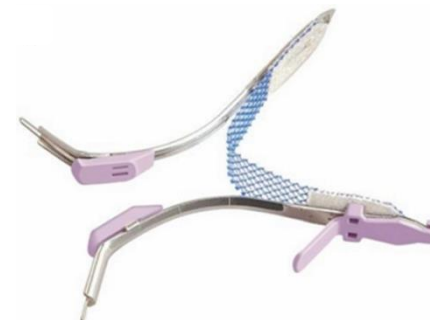

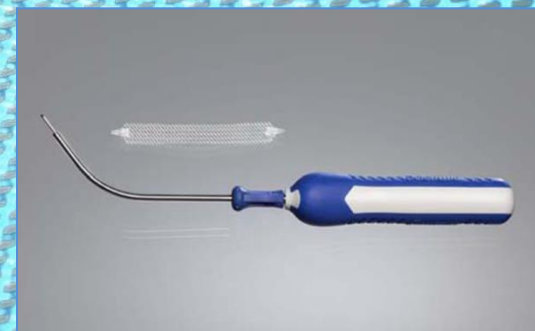

Stress incontinence maschile

Sfintere artificiale
AMS800

Sling sottouretrali

Sling 'aggiustabili'

Nuovi sfinteri
artificiali



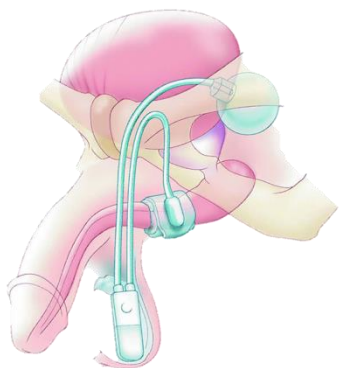

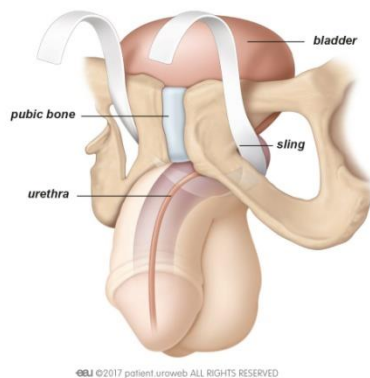

©IU ©2017 patient.uroweb ALL RIGHTS RESERVED

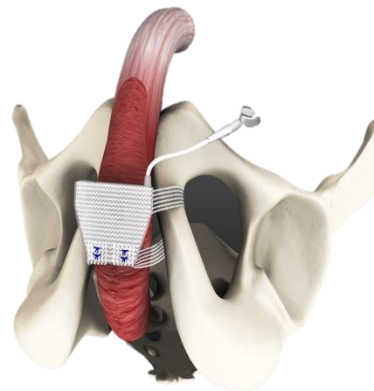

Urgency incontinence

Enterocistoplastica

Neuromodulazione
sacrale/tibiale

Tossina botulinica



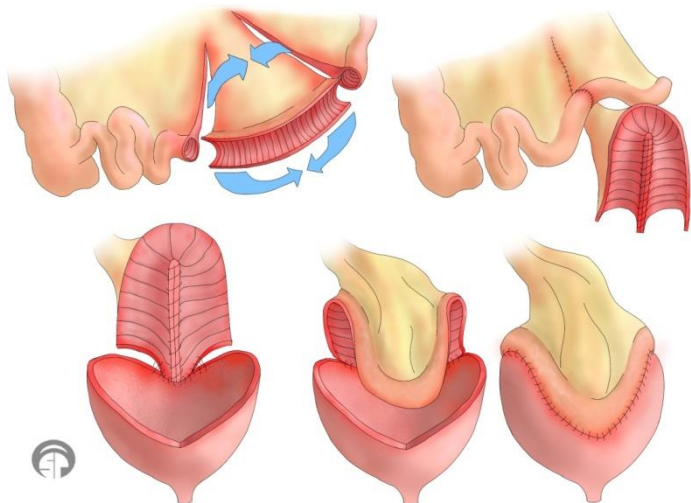

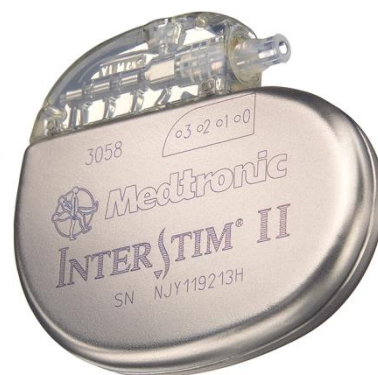

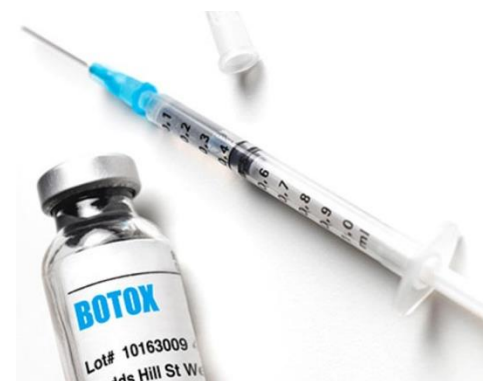

Nuovi sistemi robotici

